External Ear**Middle Ear****Internal Ear**



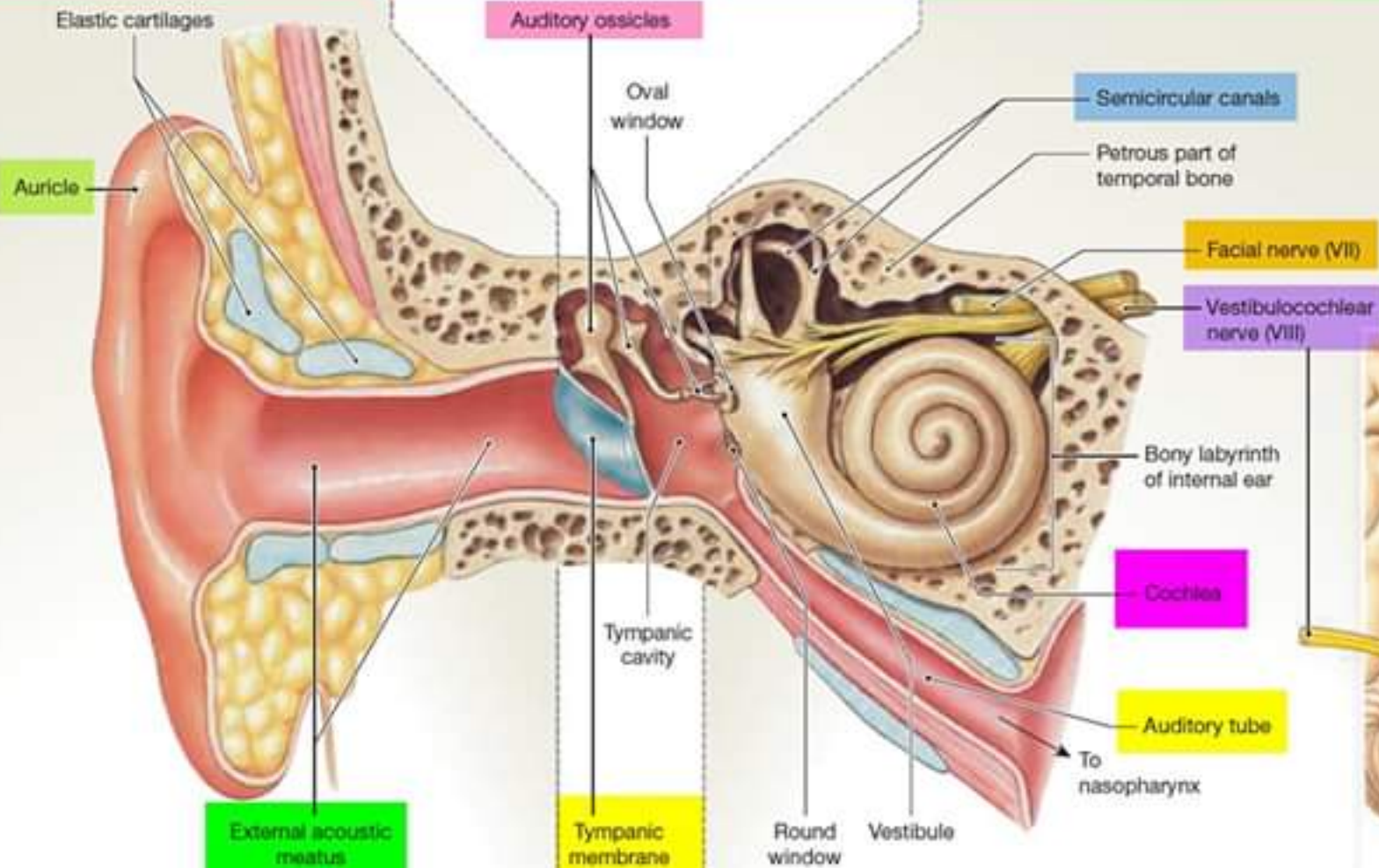

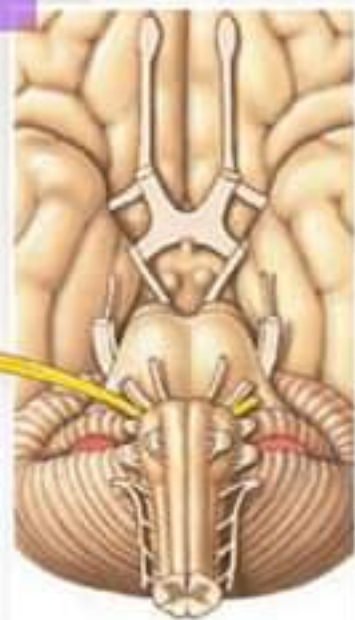

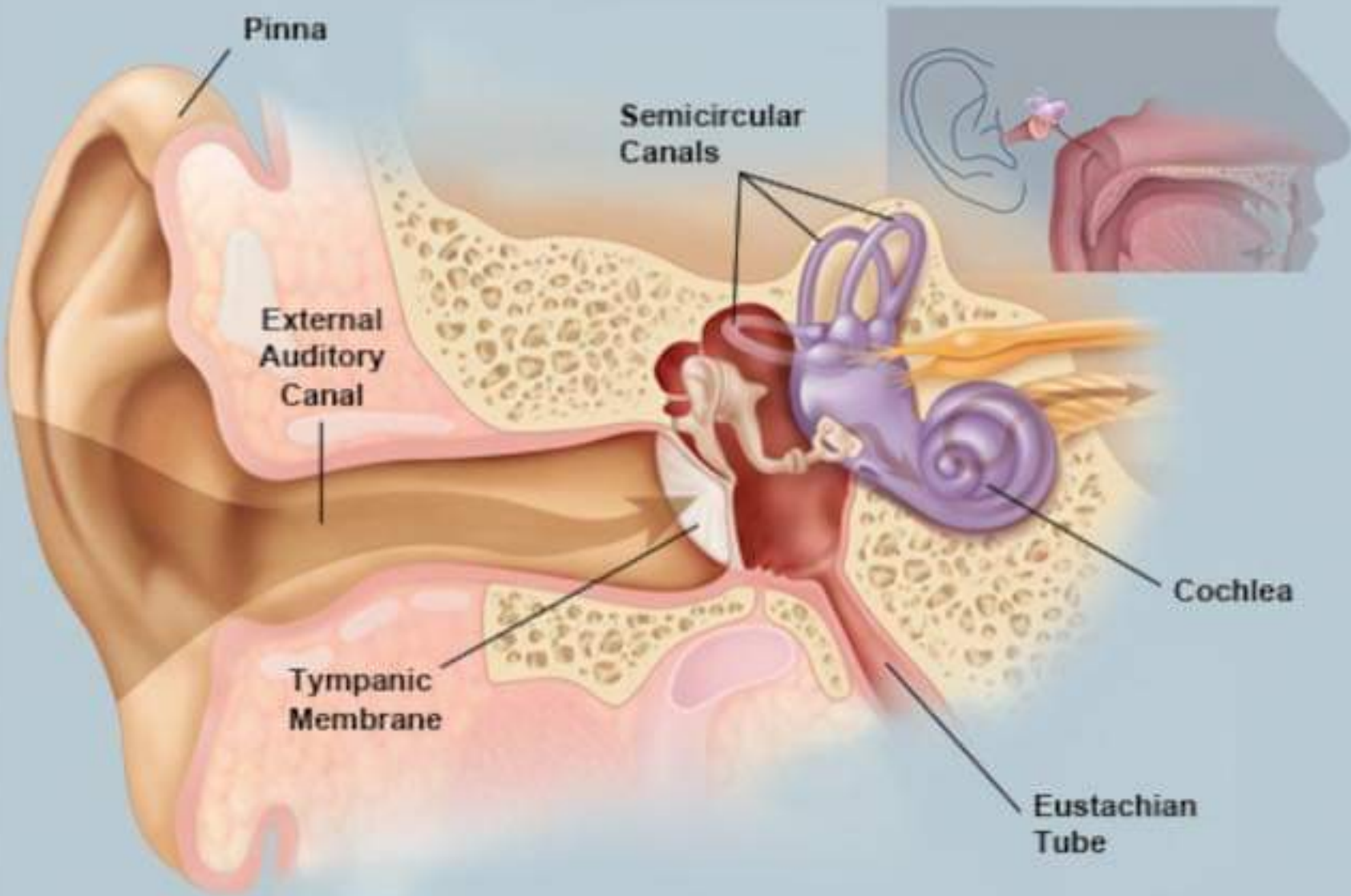

Cochlear Duct

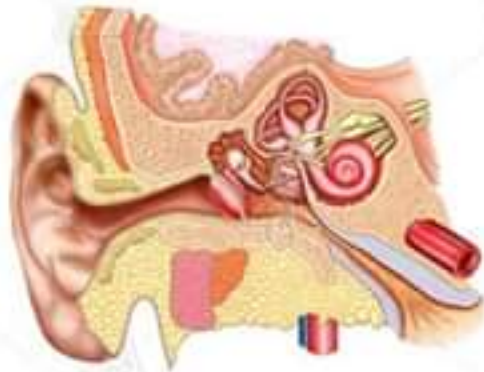

Vestibulocochlear nerve (VIII)



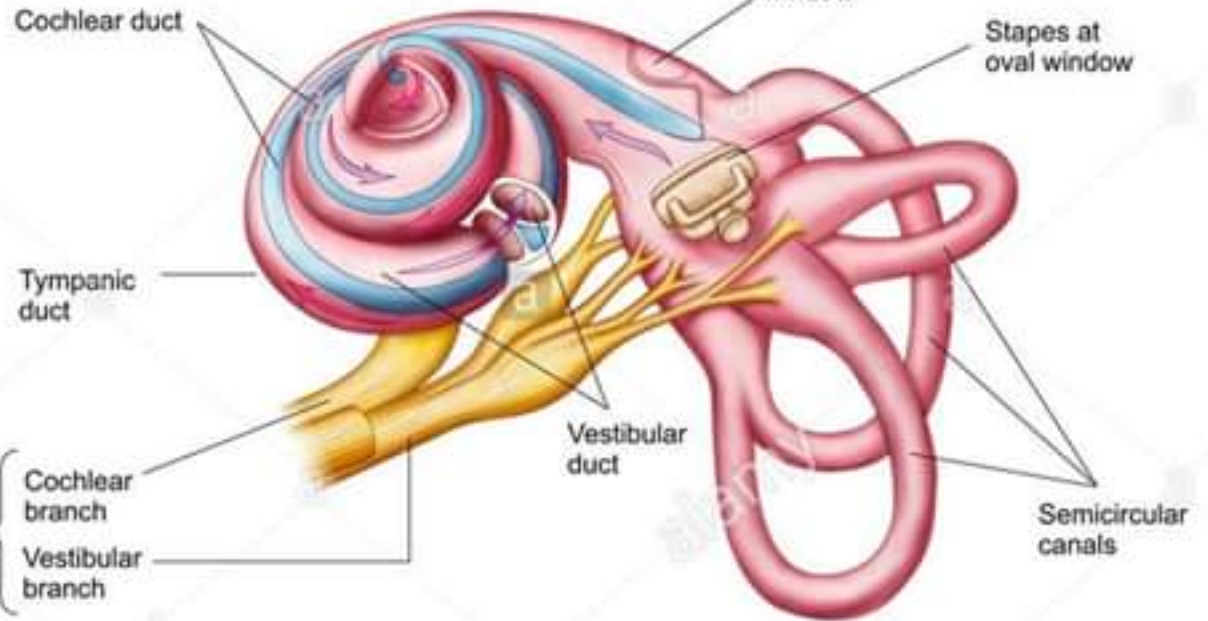

a

a





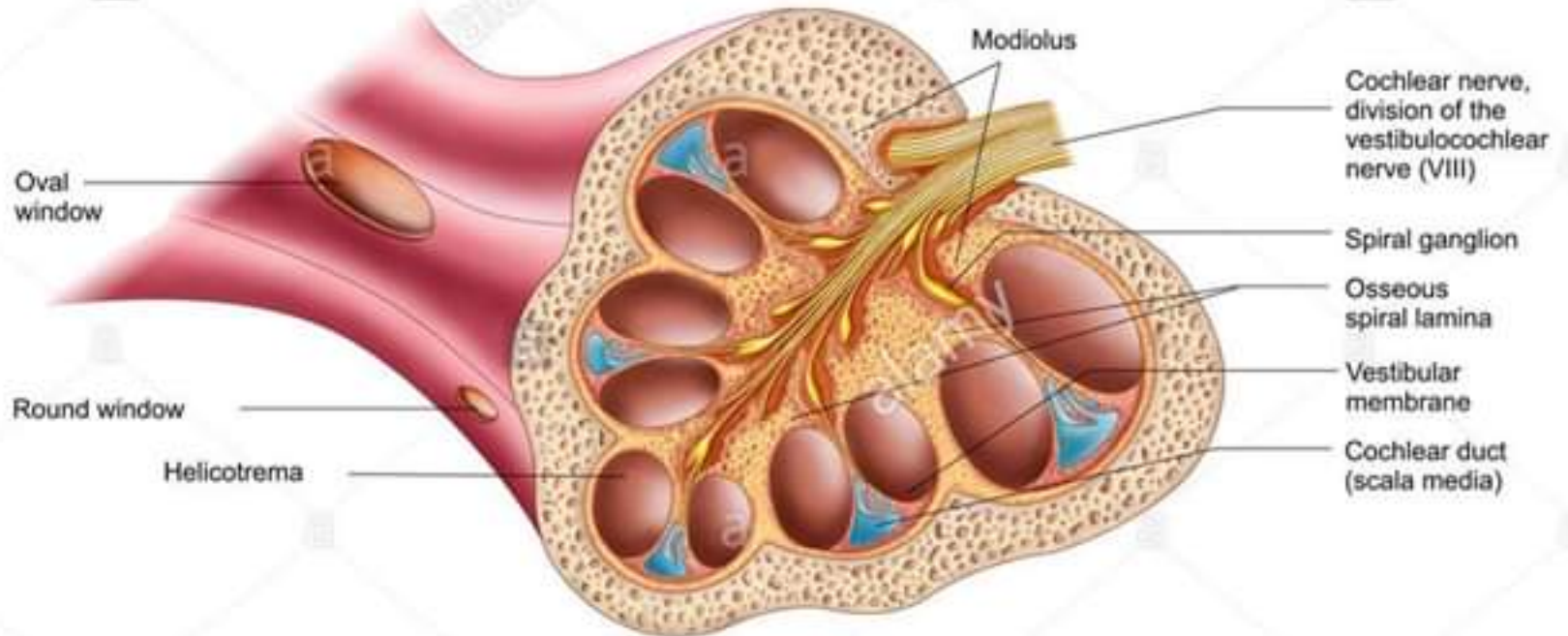

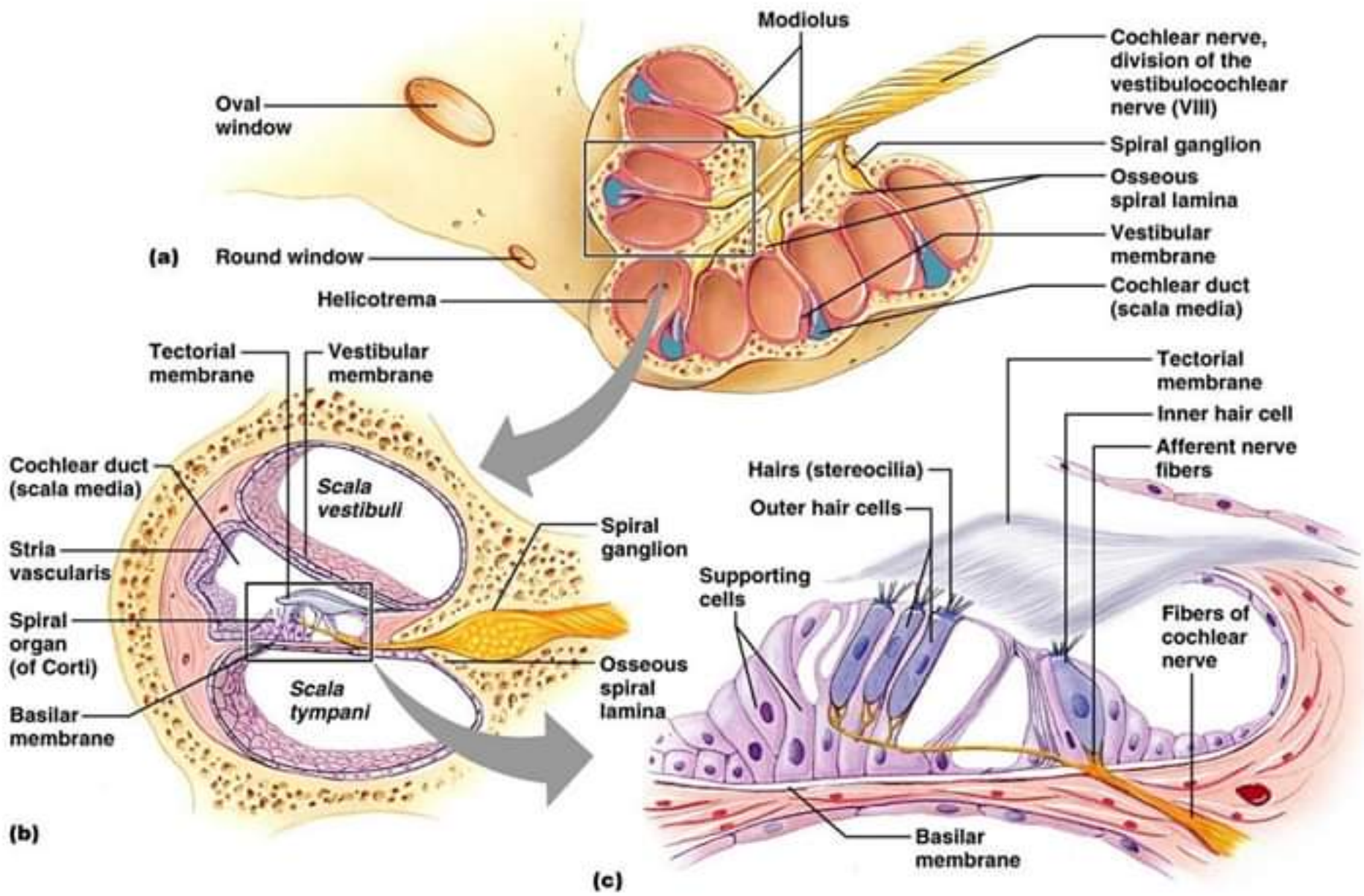

The Internal Ear

