

Bulla

“A large fluid-filled blister”



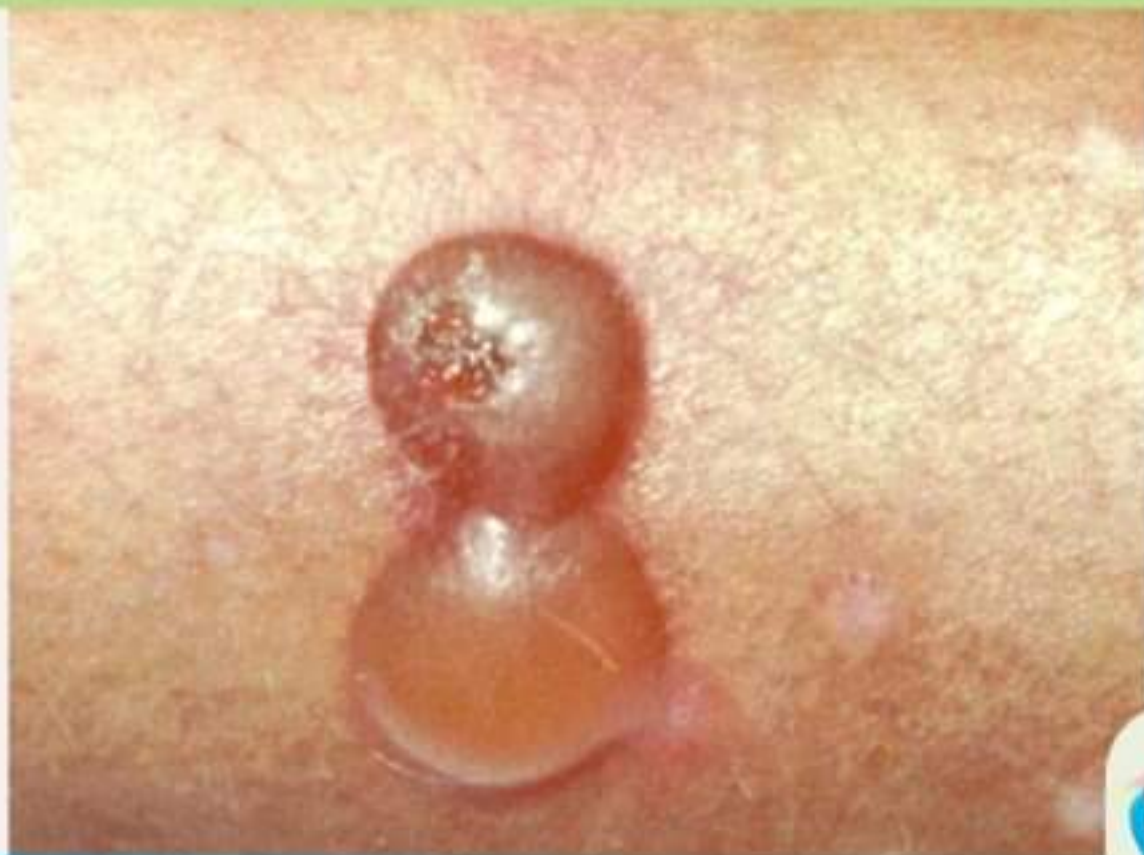

Macule

“Flat, circumscribed non-palpable lesion”



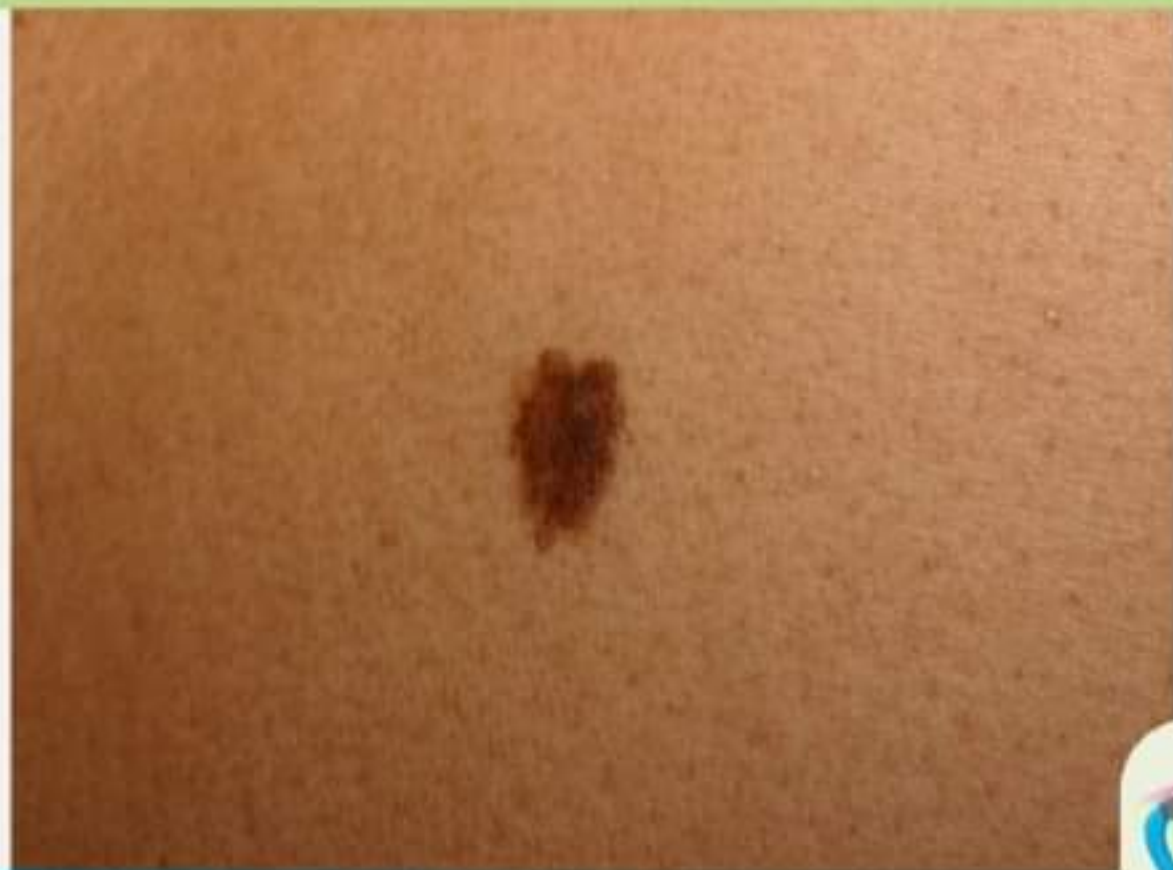

Nodule

“Large papule (>0.5 cm)”



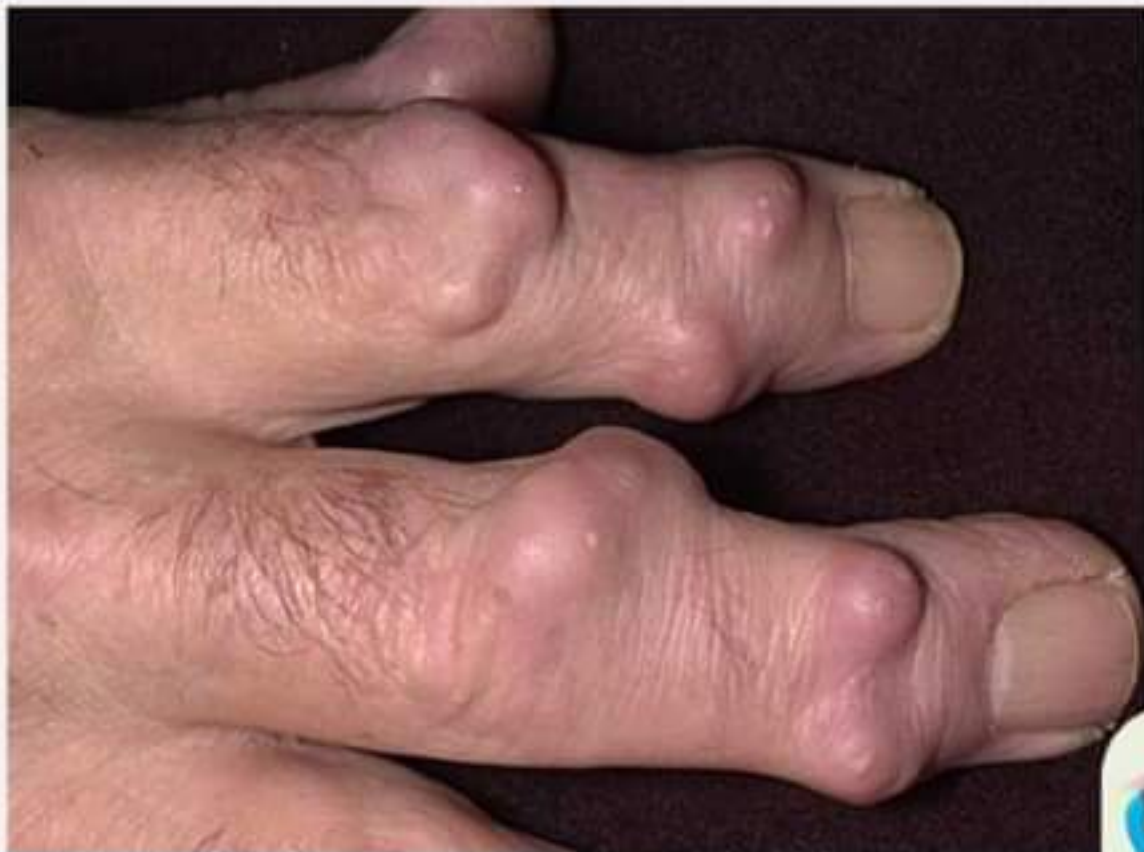

Papule

“Small palpable, circumscribed lesion (<0.5 cm)”



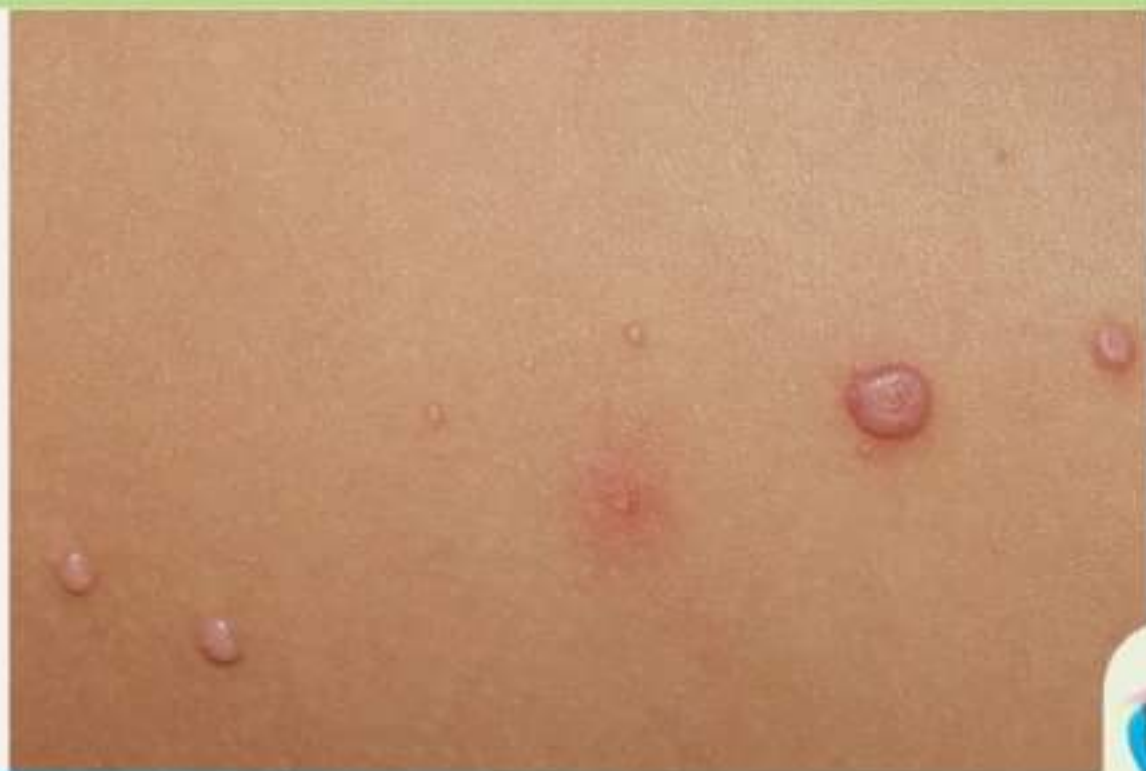

Petechia

“Pinpoint-sized macule of blood in the skin”



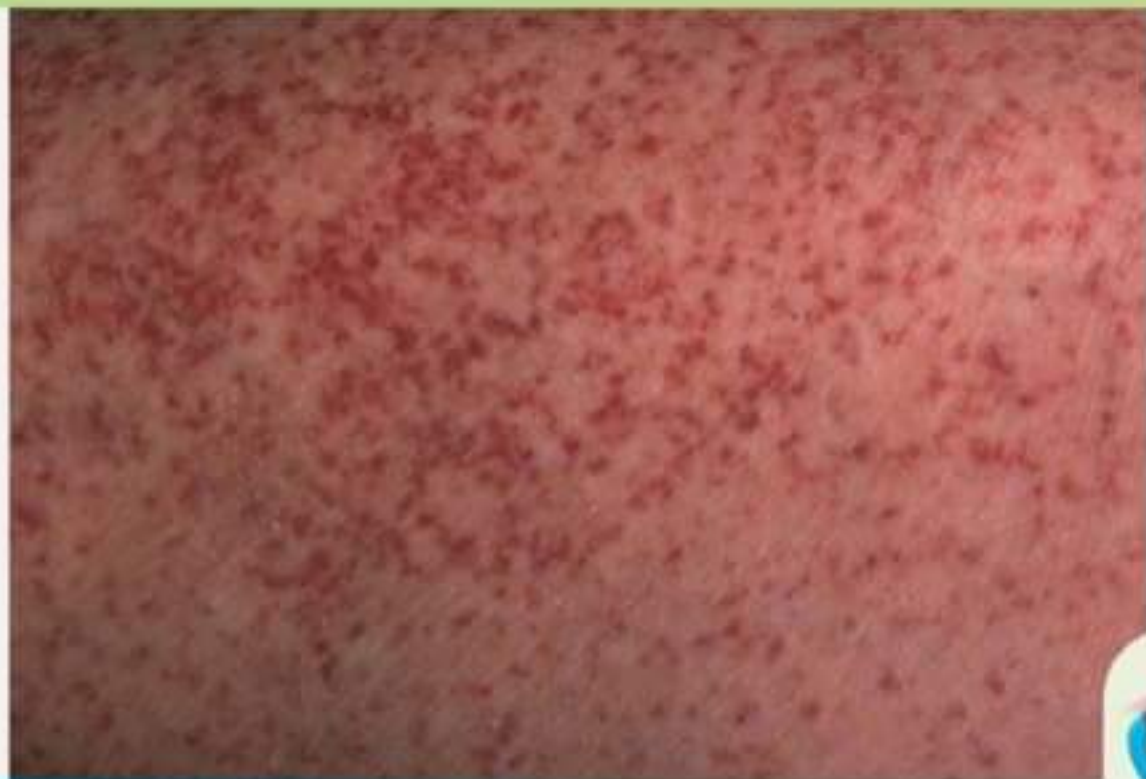

Plaque

“Large flat-topped, elevated, palpable lesion”



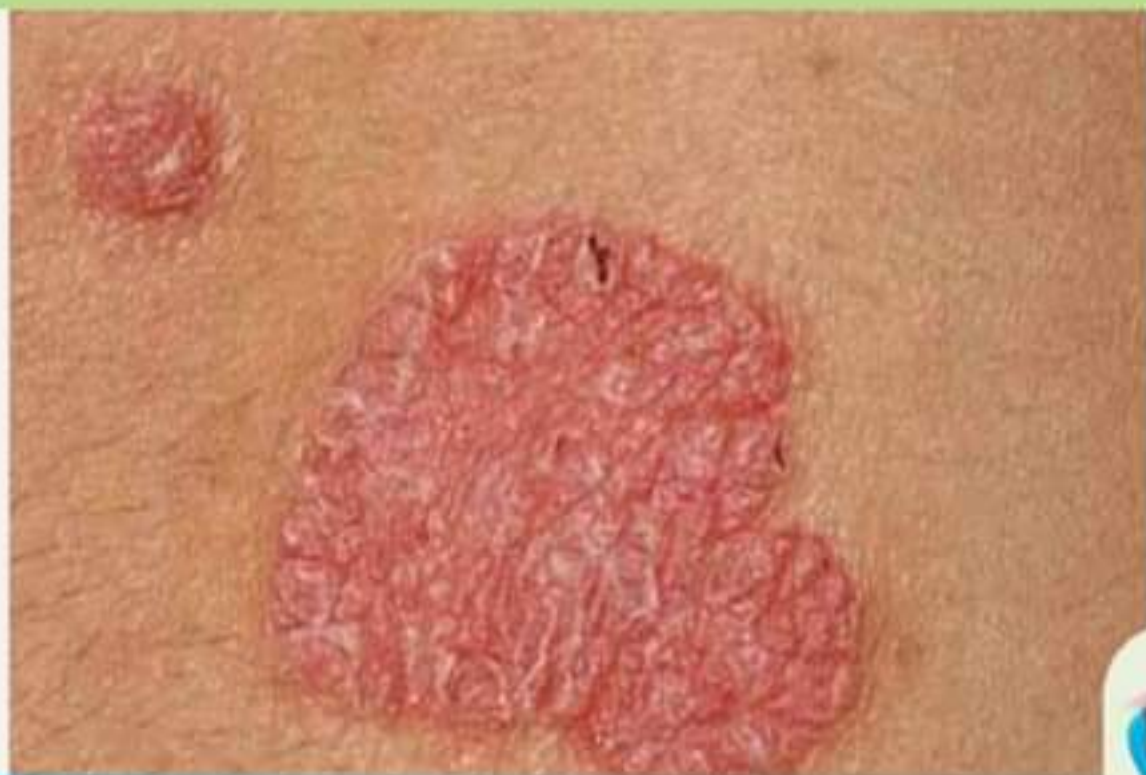

Purpura

“Larger macule or papule of blood in the skin which does not blanch on pressure”



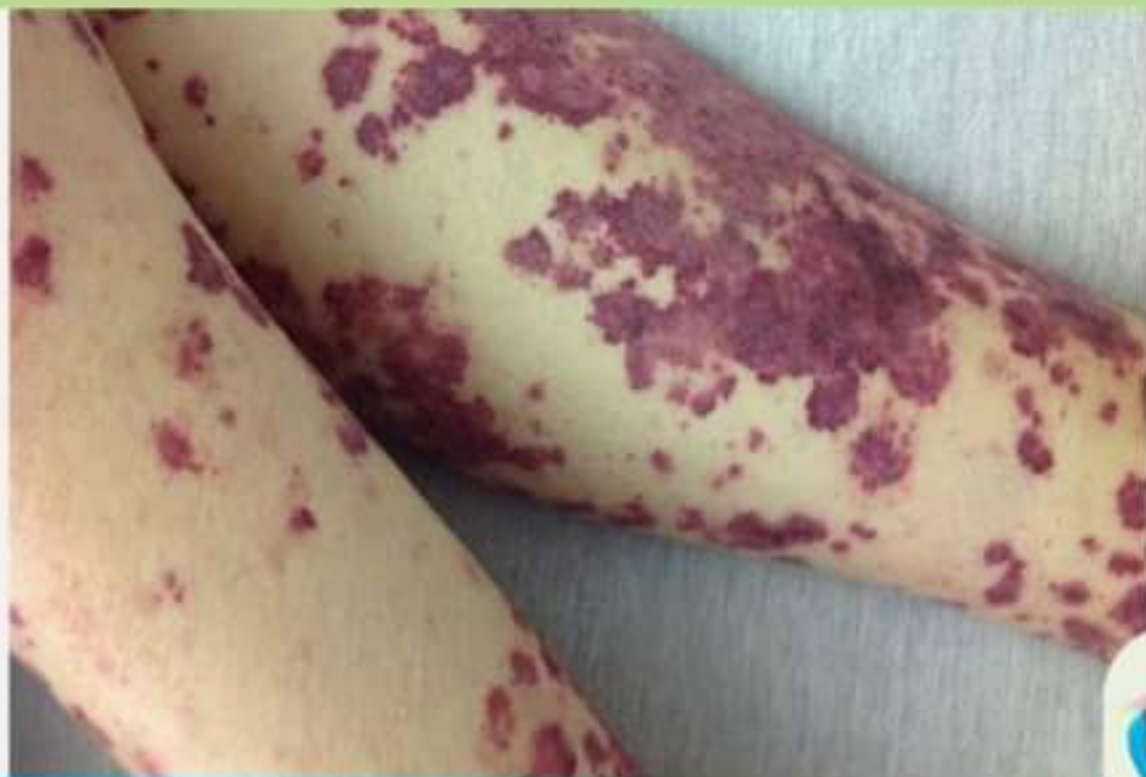

Pustule

“Yellowish white pus-filled lesion”



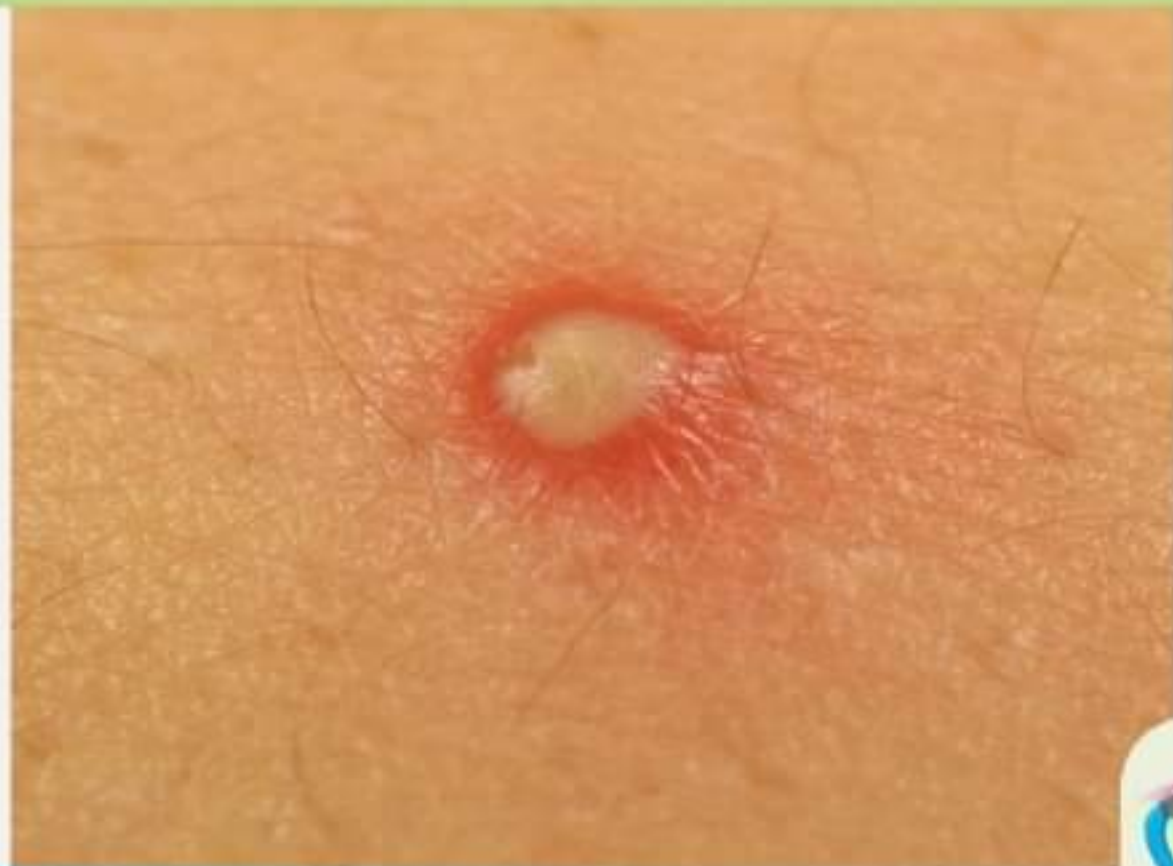

Scaly

“Visible flaking and shedding of surface skin”



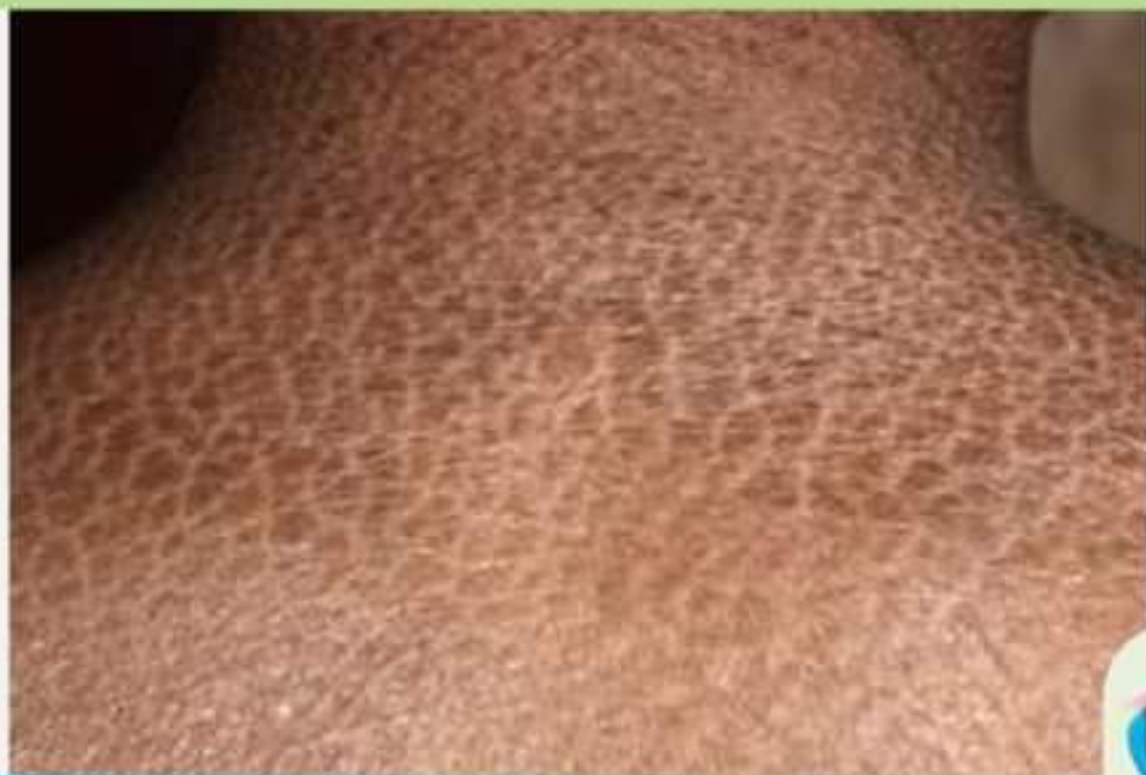

Telangiectasia

“Abnormal visible dilatation of blood vessels”



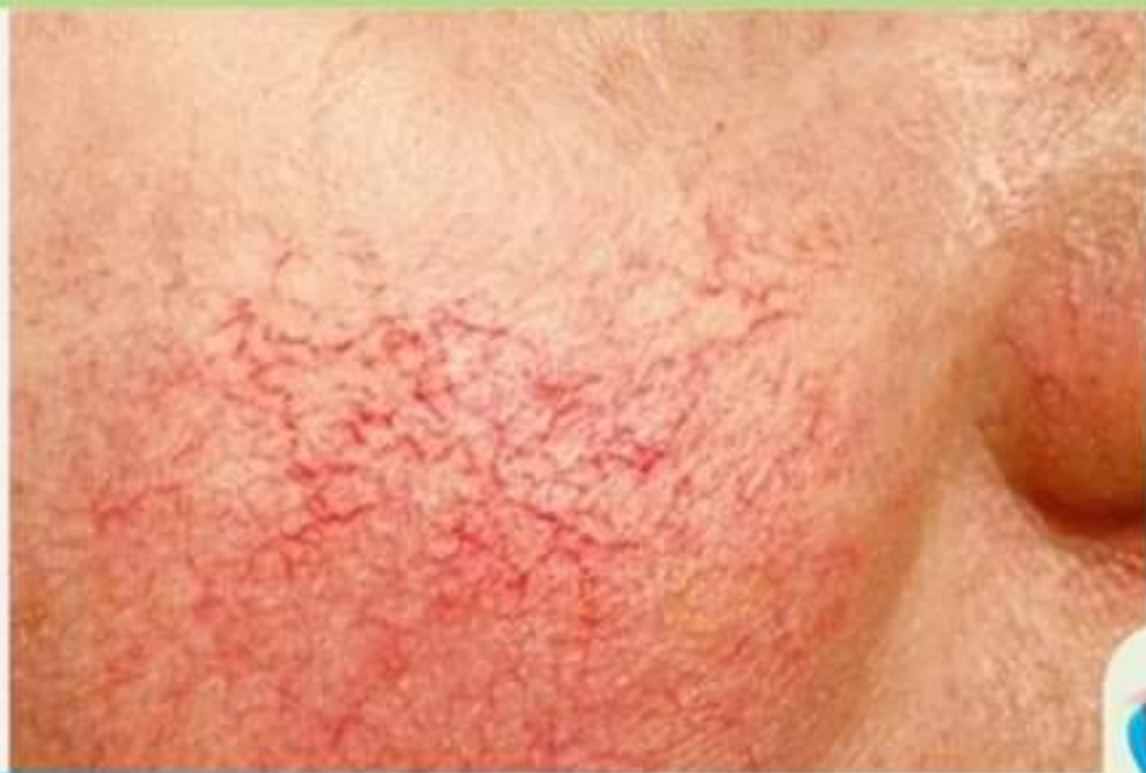

Ulcer

“Deeper denuded area of skin (full epidermal and dermal loss)”



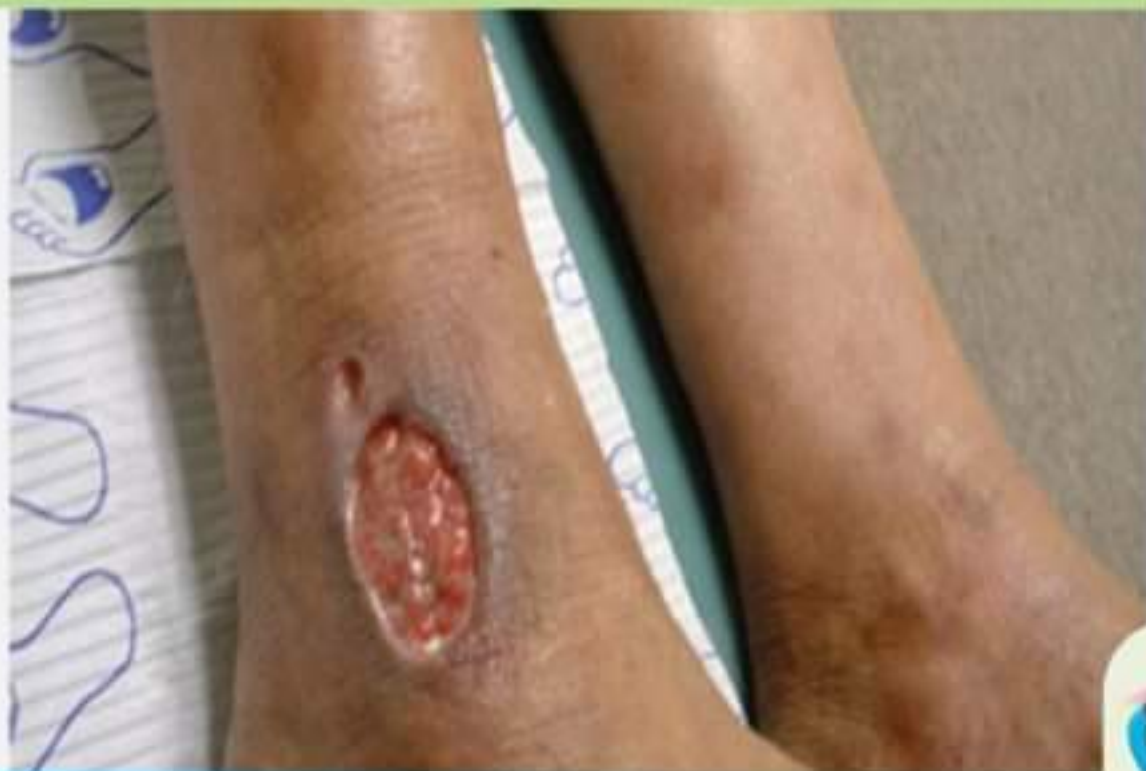

Crusted

“Dried serum or exudate on the skin”



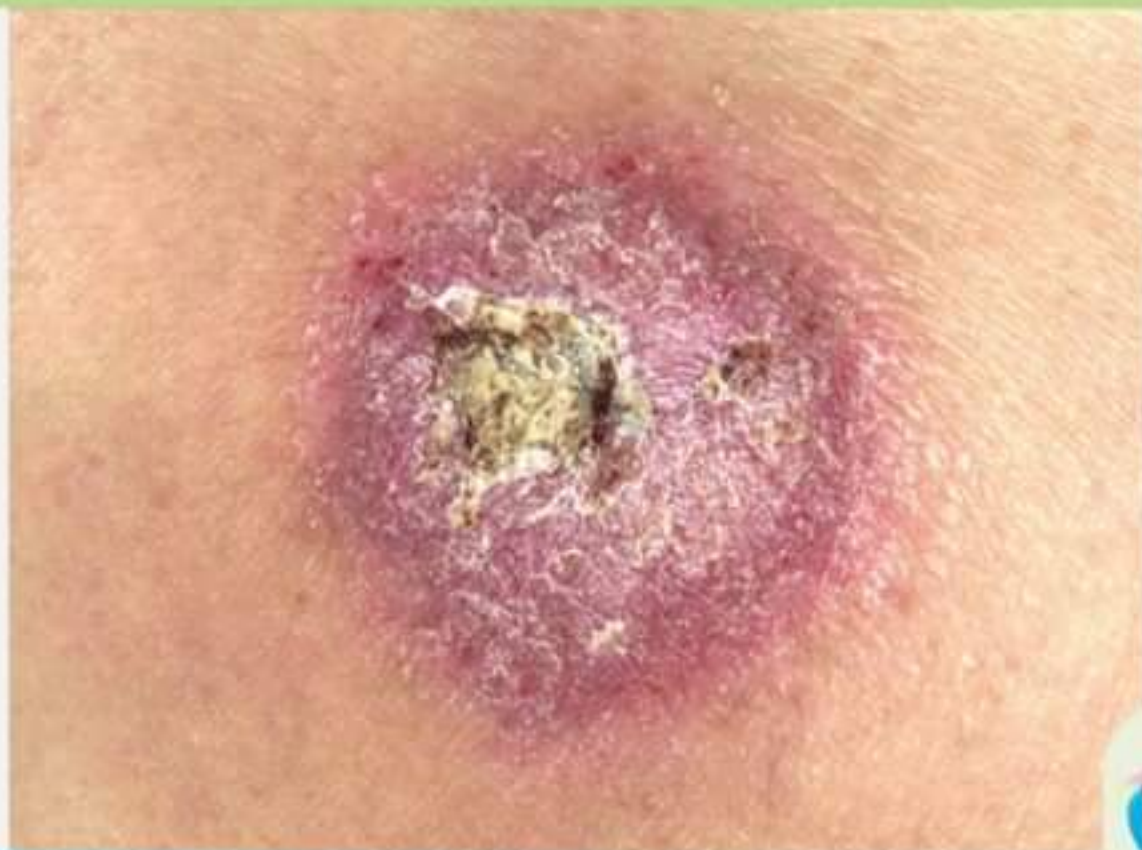

Weal / Wheal

“Itchy raised ‘nettle rash’-like swelling due to dermal edema”



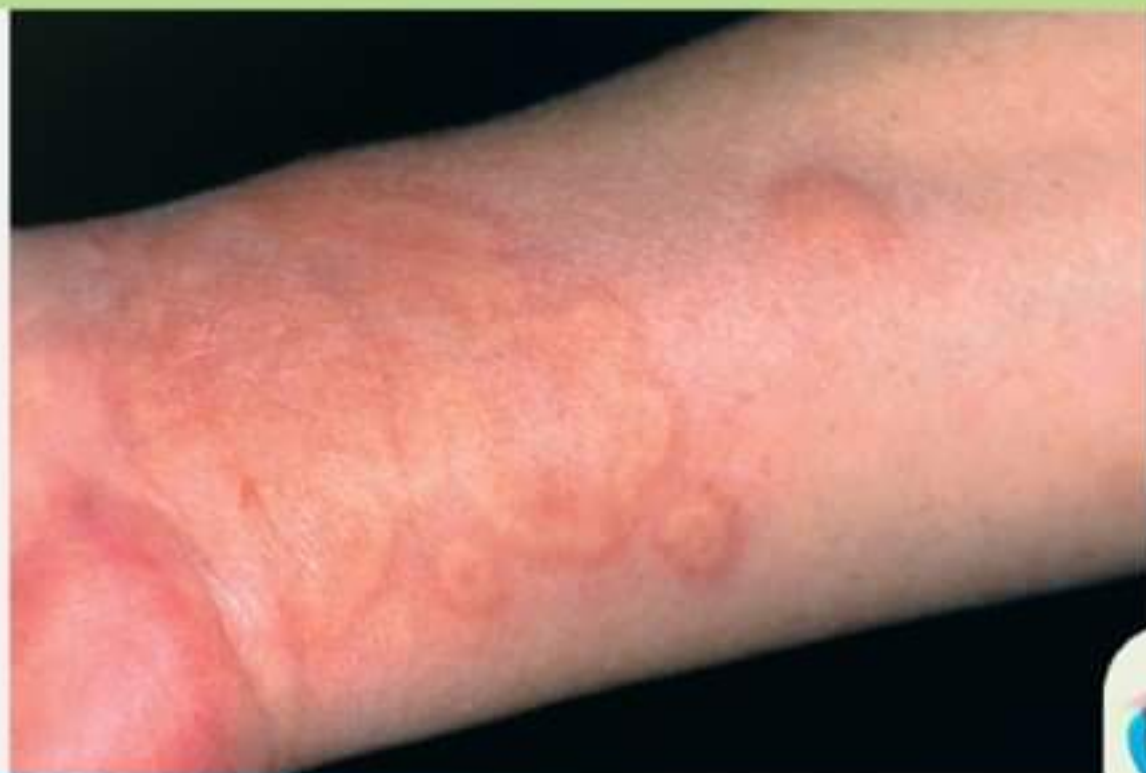

Ecchymosis

“Large confluent area of purpura
(‘bruise’)”



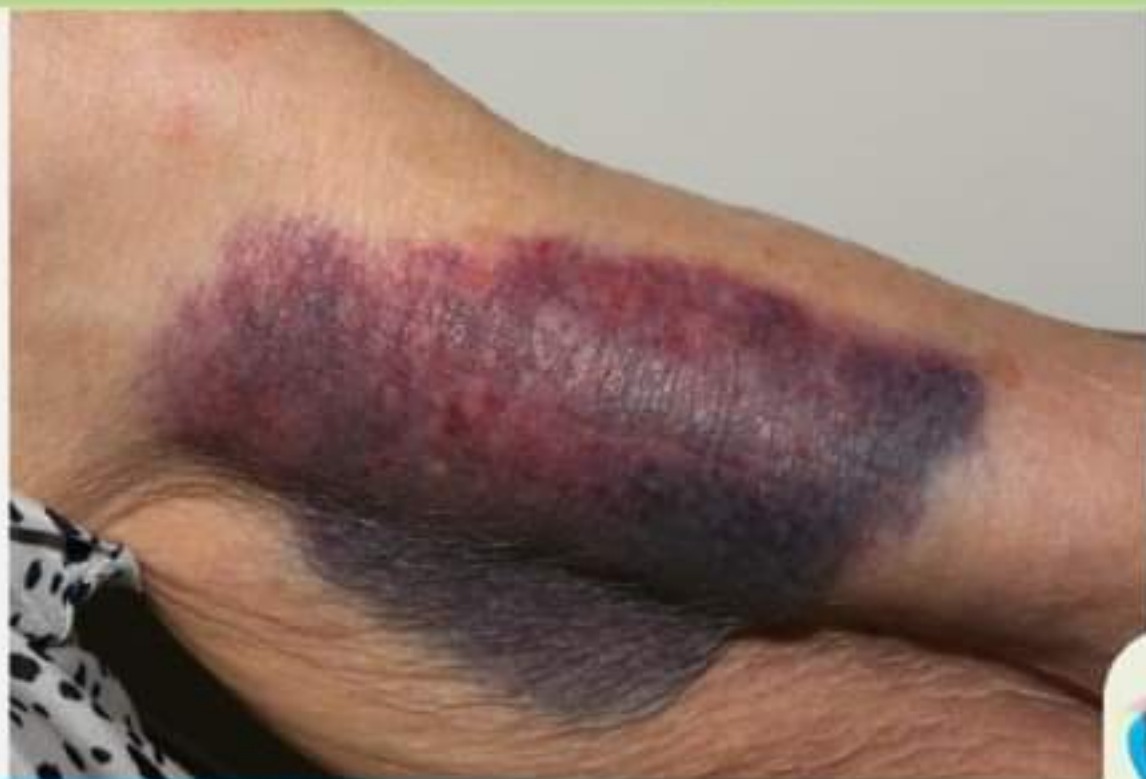

Vesicle

“A small fluid-filled blister”



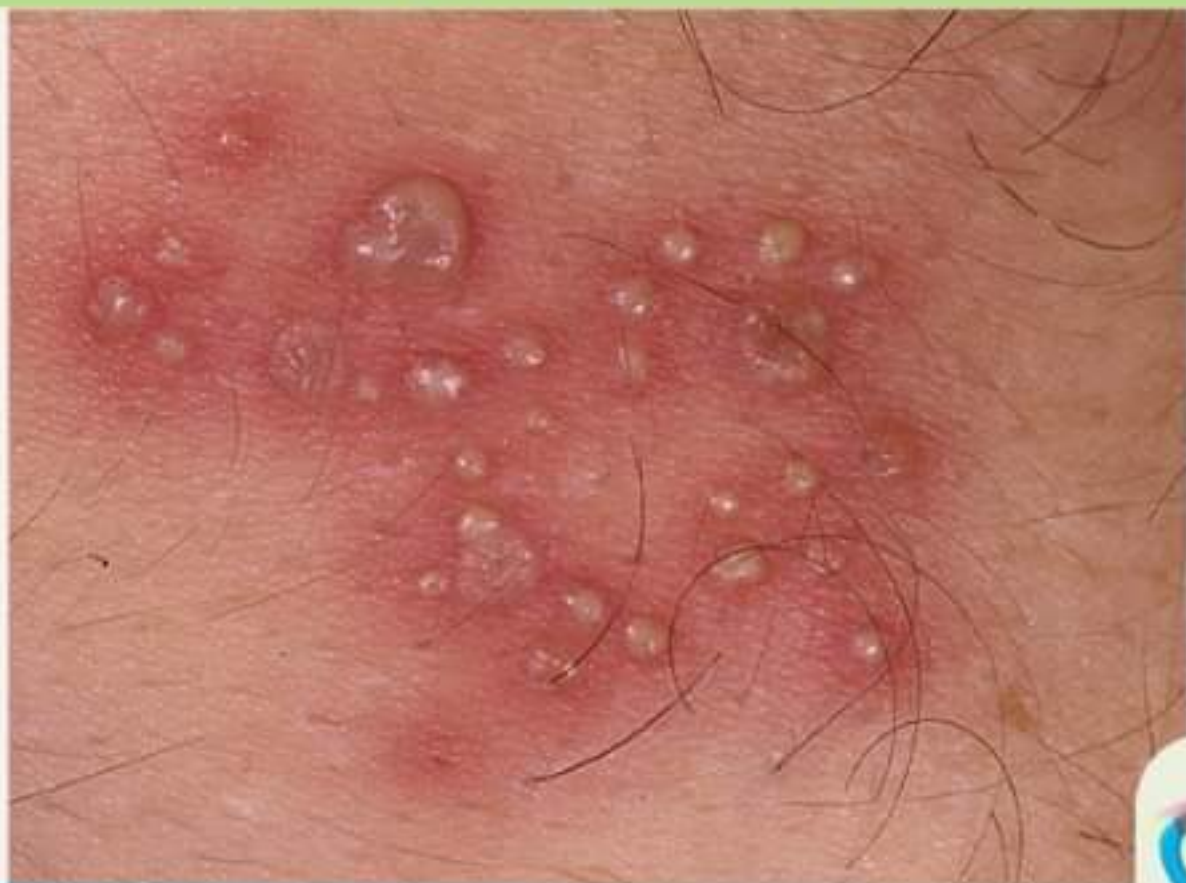

Skin Atrophy

“Thinning of the skin”



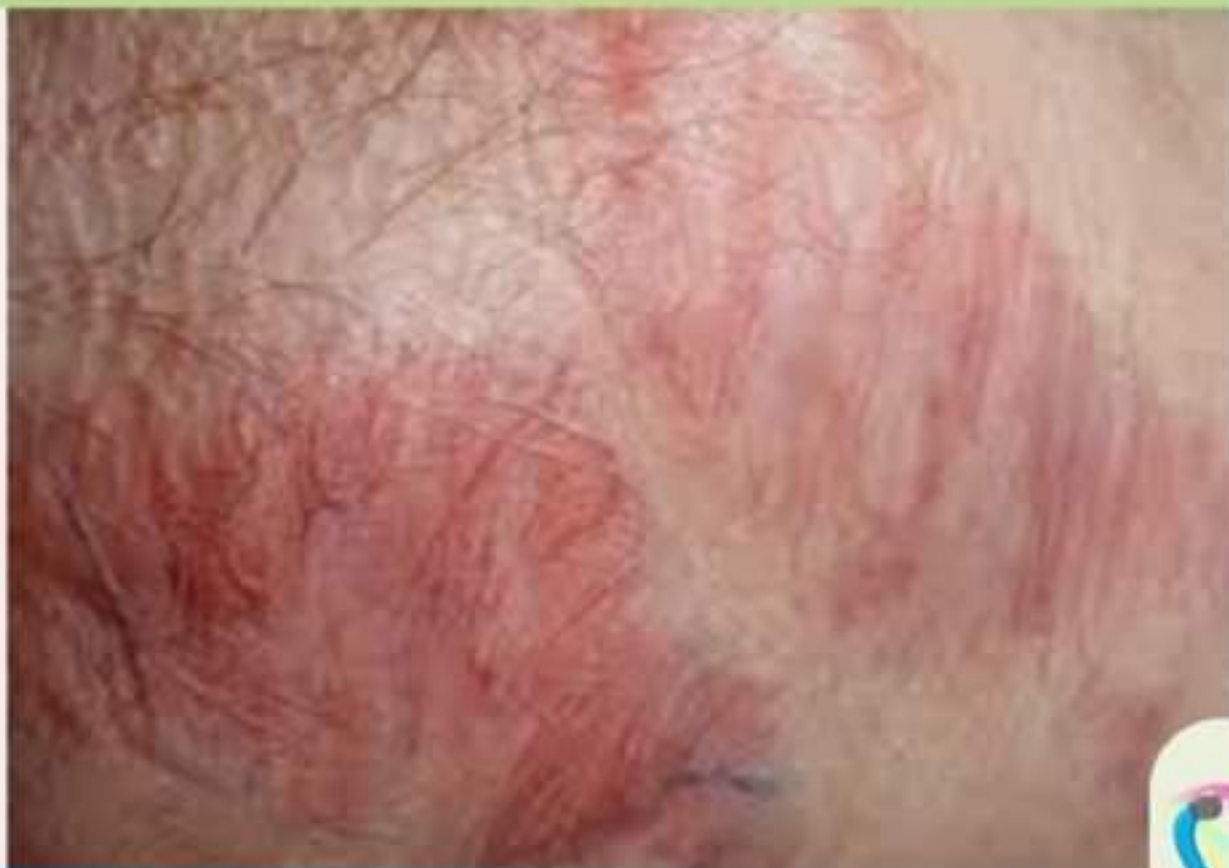

Erosion

“Denuded area of skin (partial epidermal loss)”



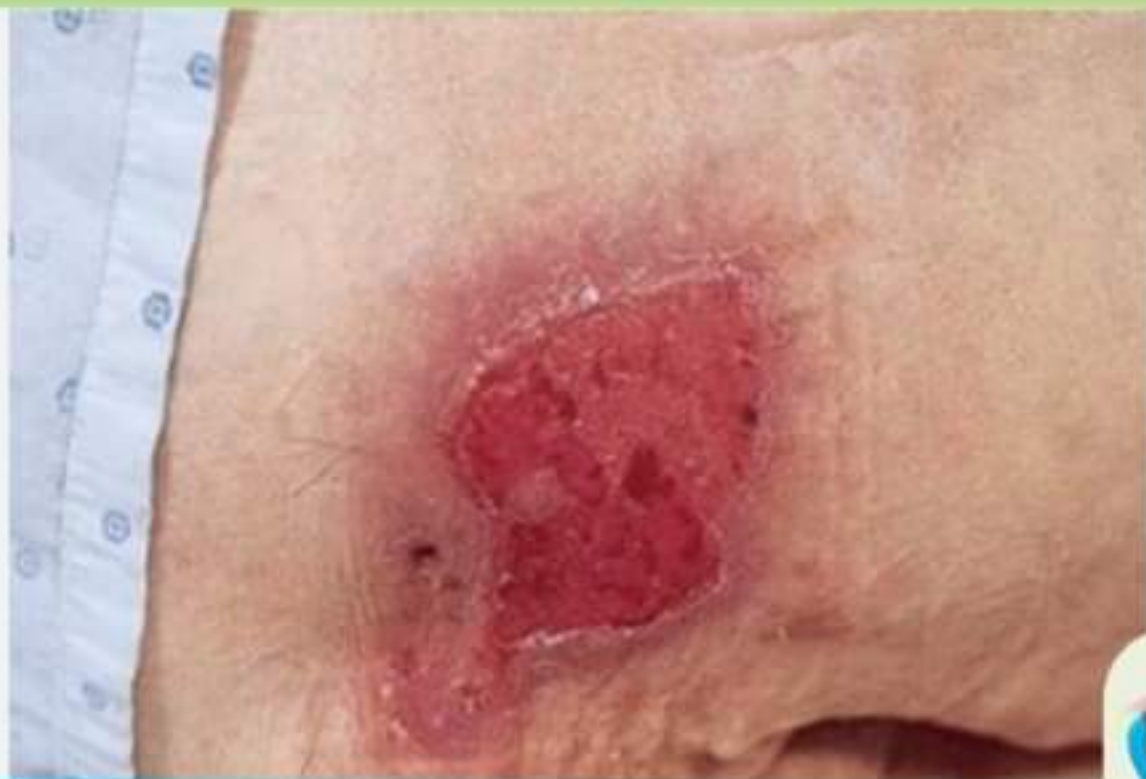

Excoriation

“Scratch mark”



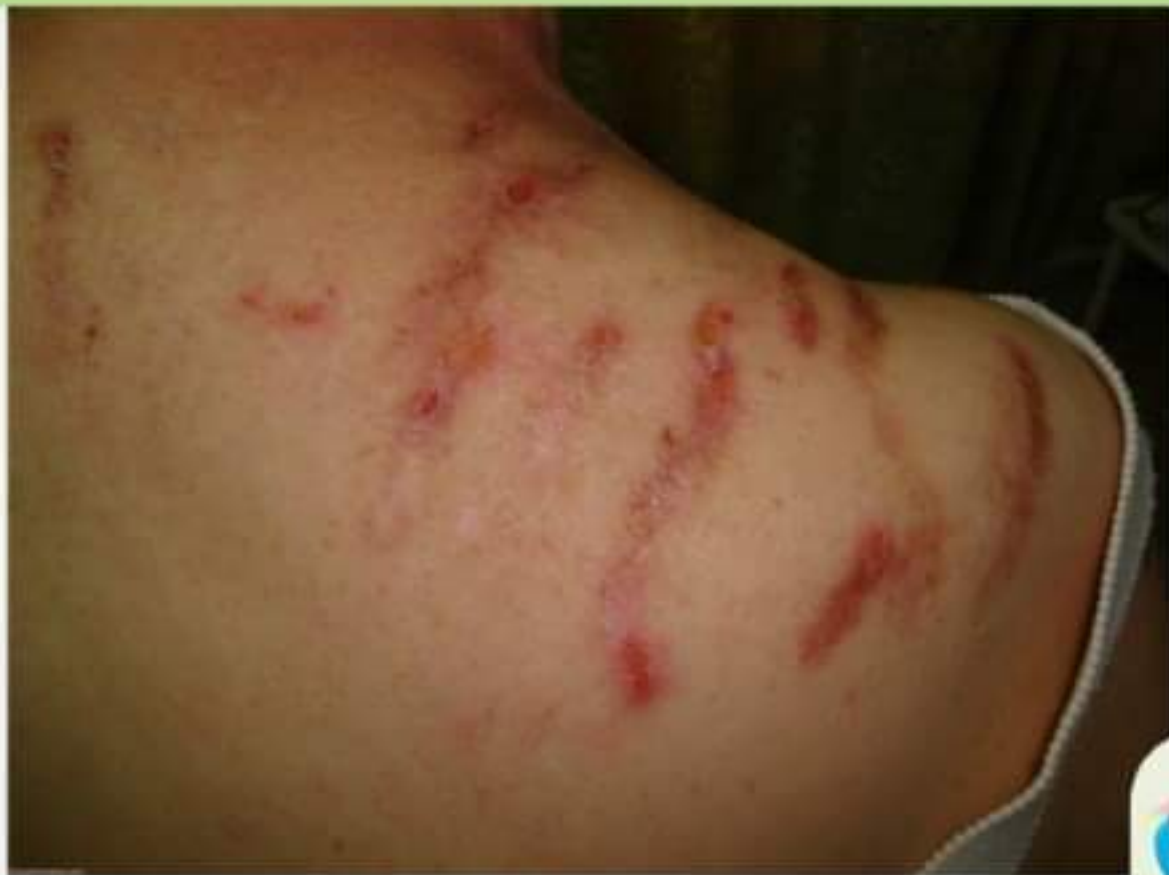

Fissure

“Deep linear crack or crevice (often in thickened skin)”



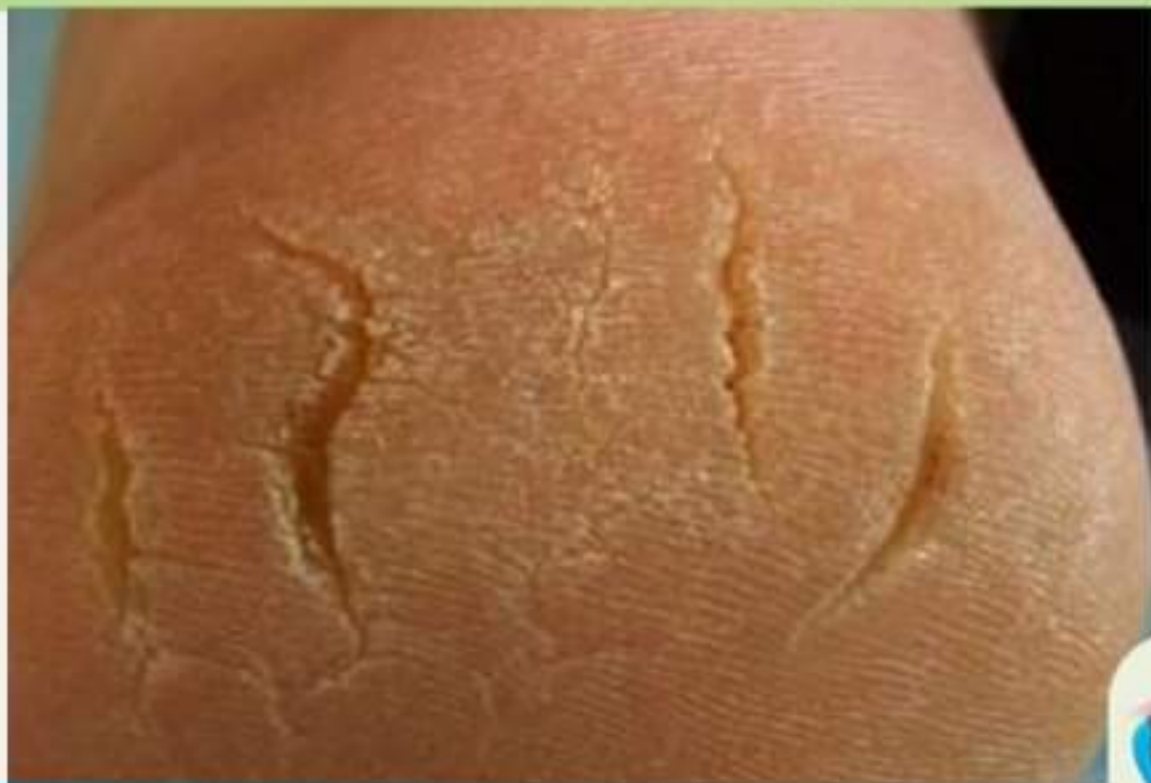

Lichenified skin

“Thickened epidermis with prominent normal skin markings”

