Blood supply of the Stomach

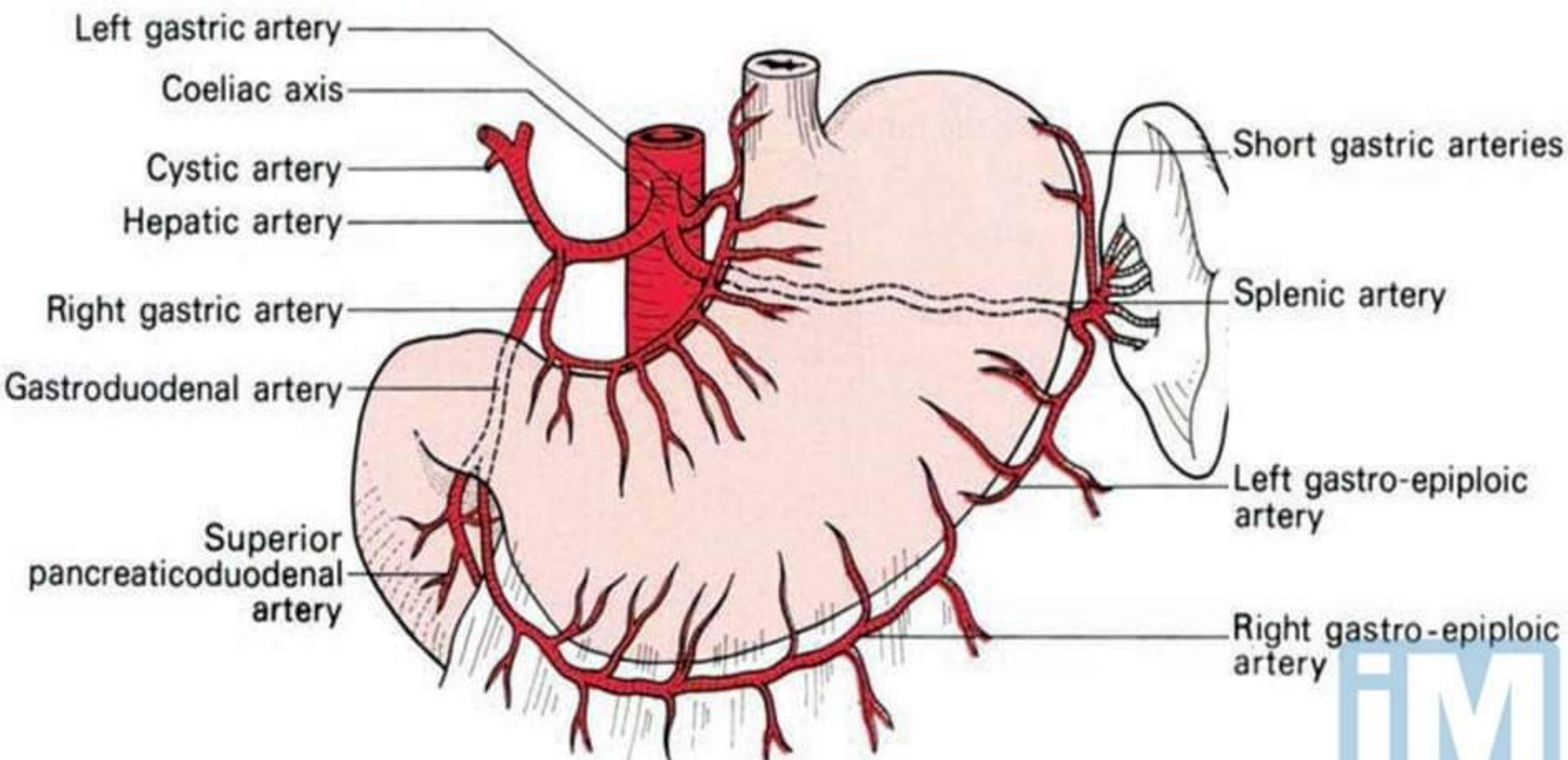

Splenic artery and vein



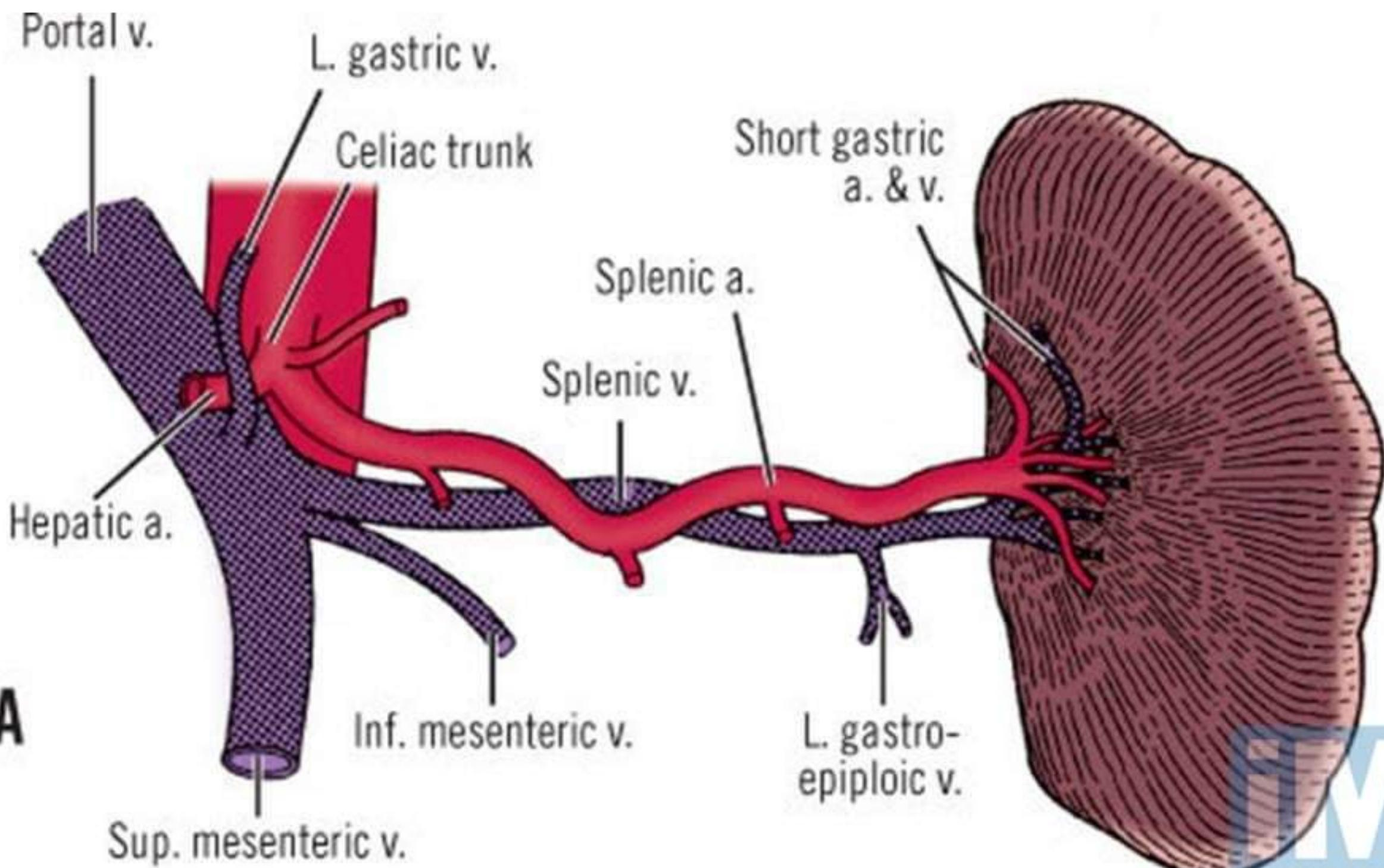

A

Arterial supply of the duodenum

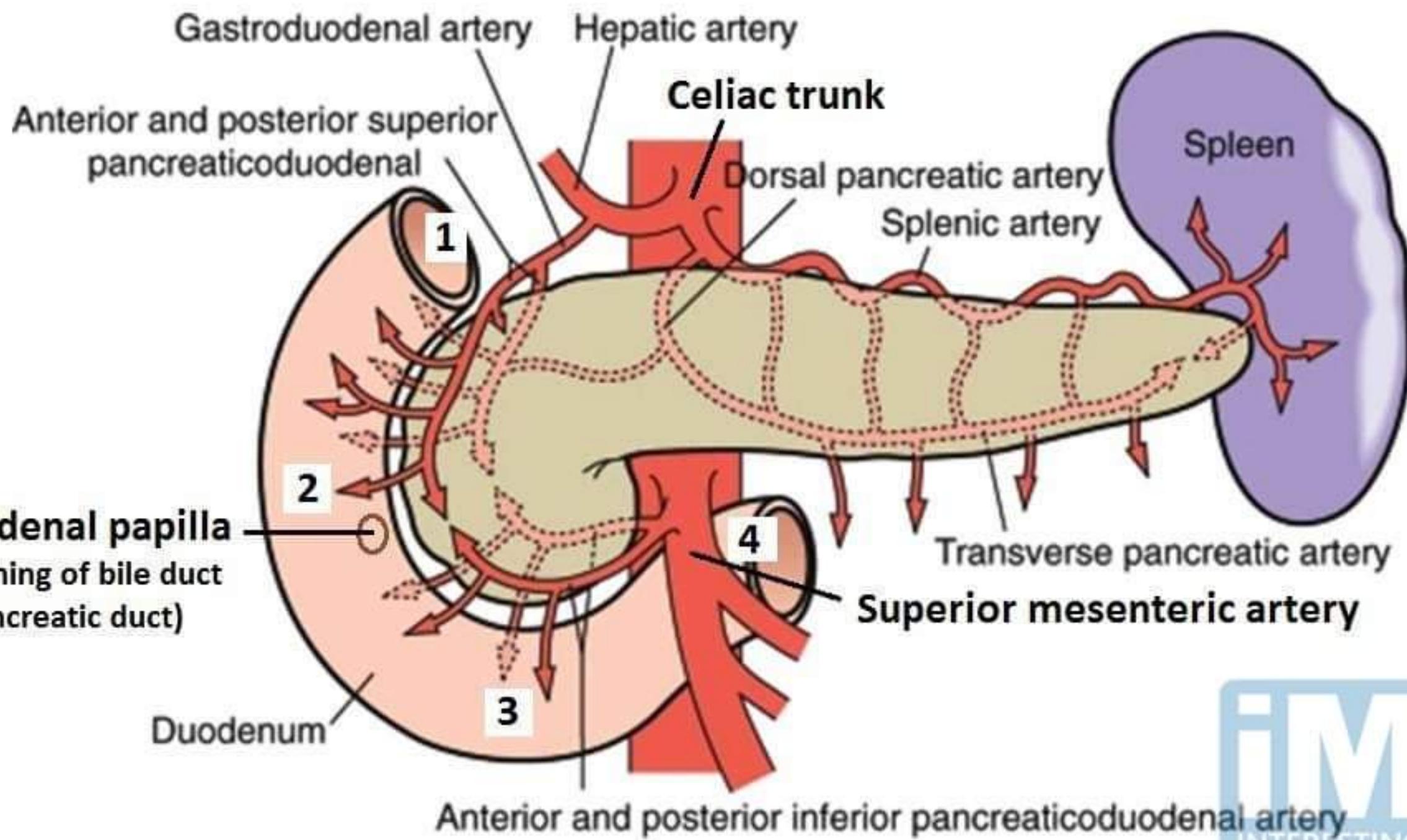

Superior mesenteric artery

A



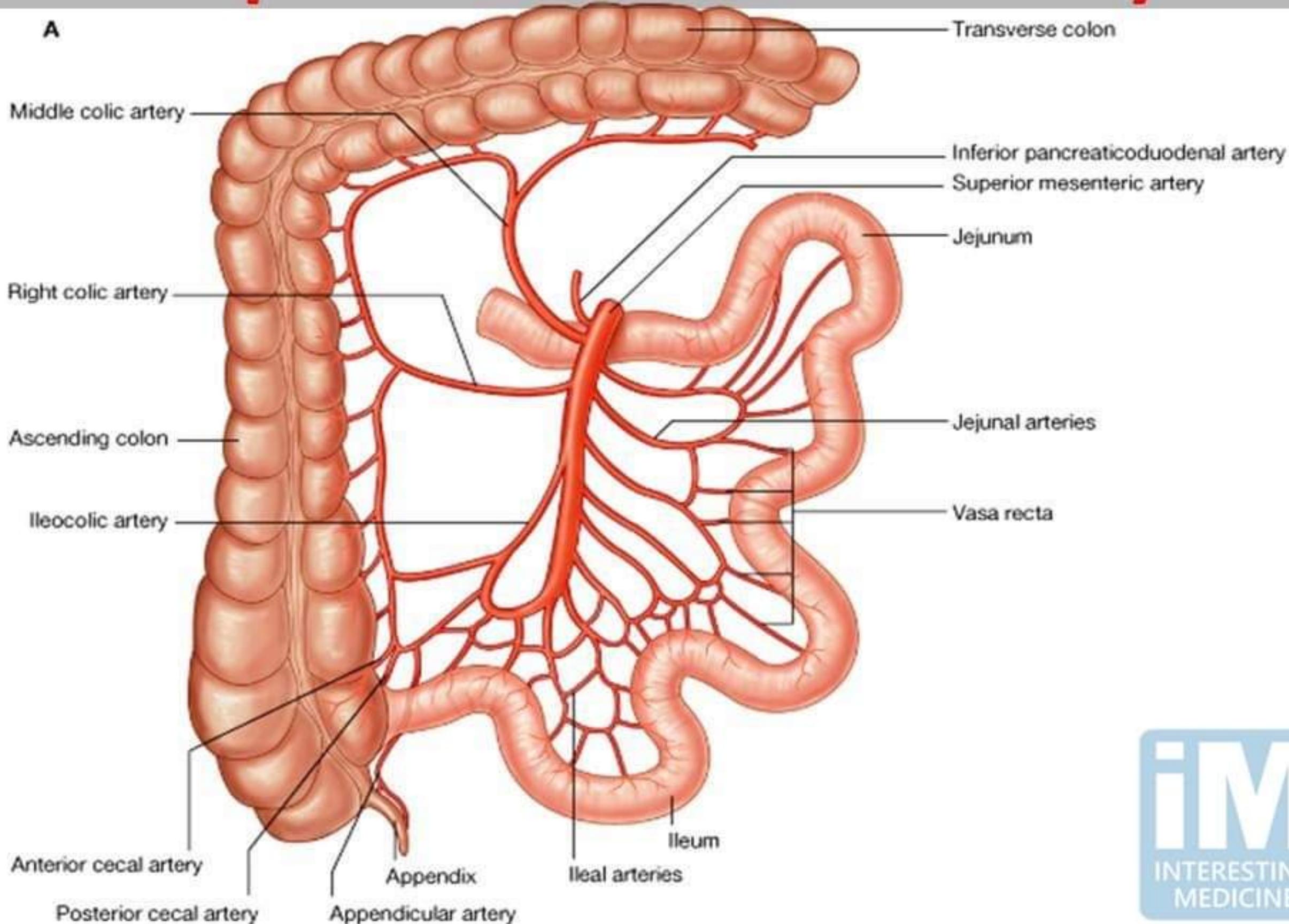

Inferior mesenteric artery



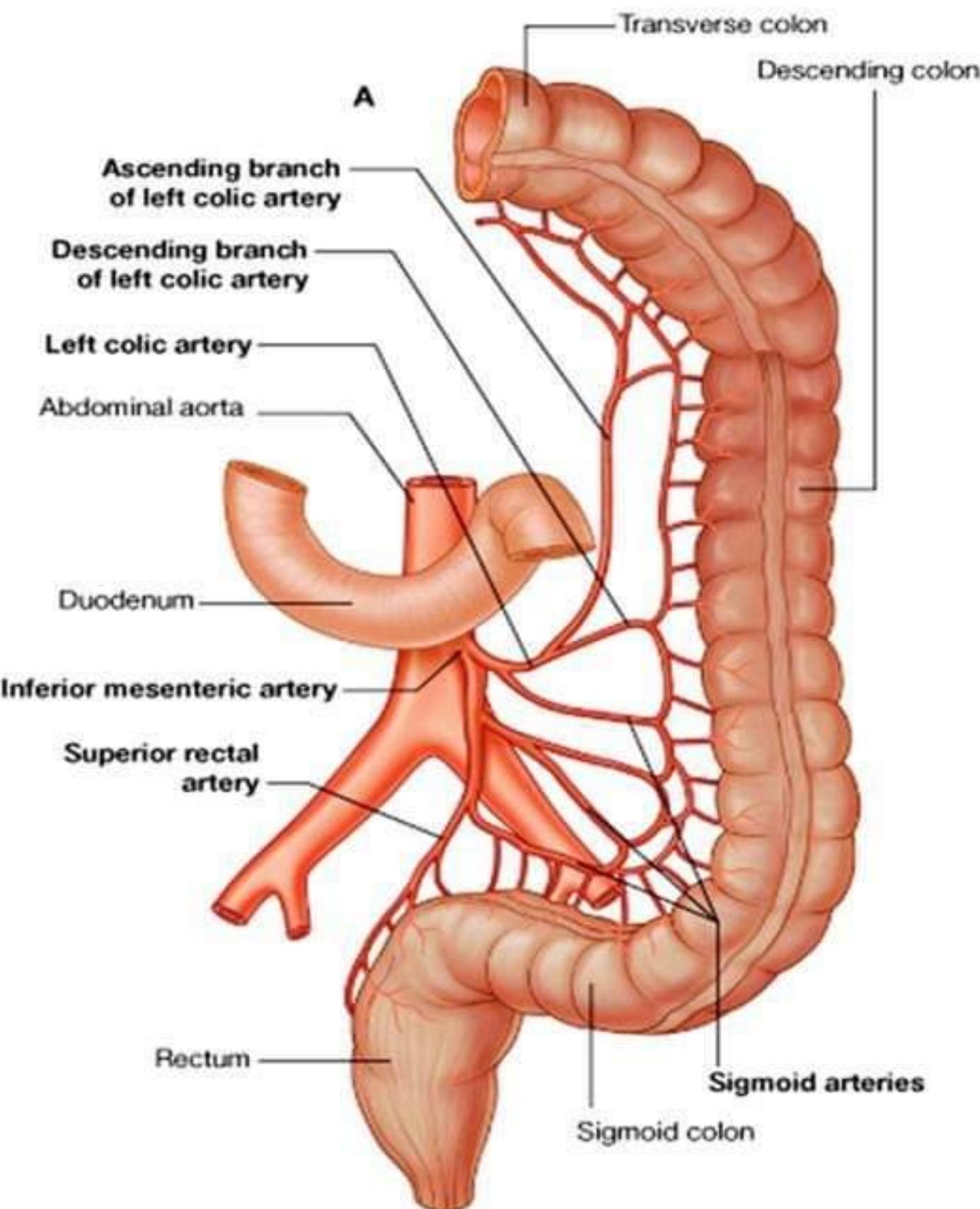

Blood supply of the Colon



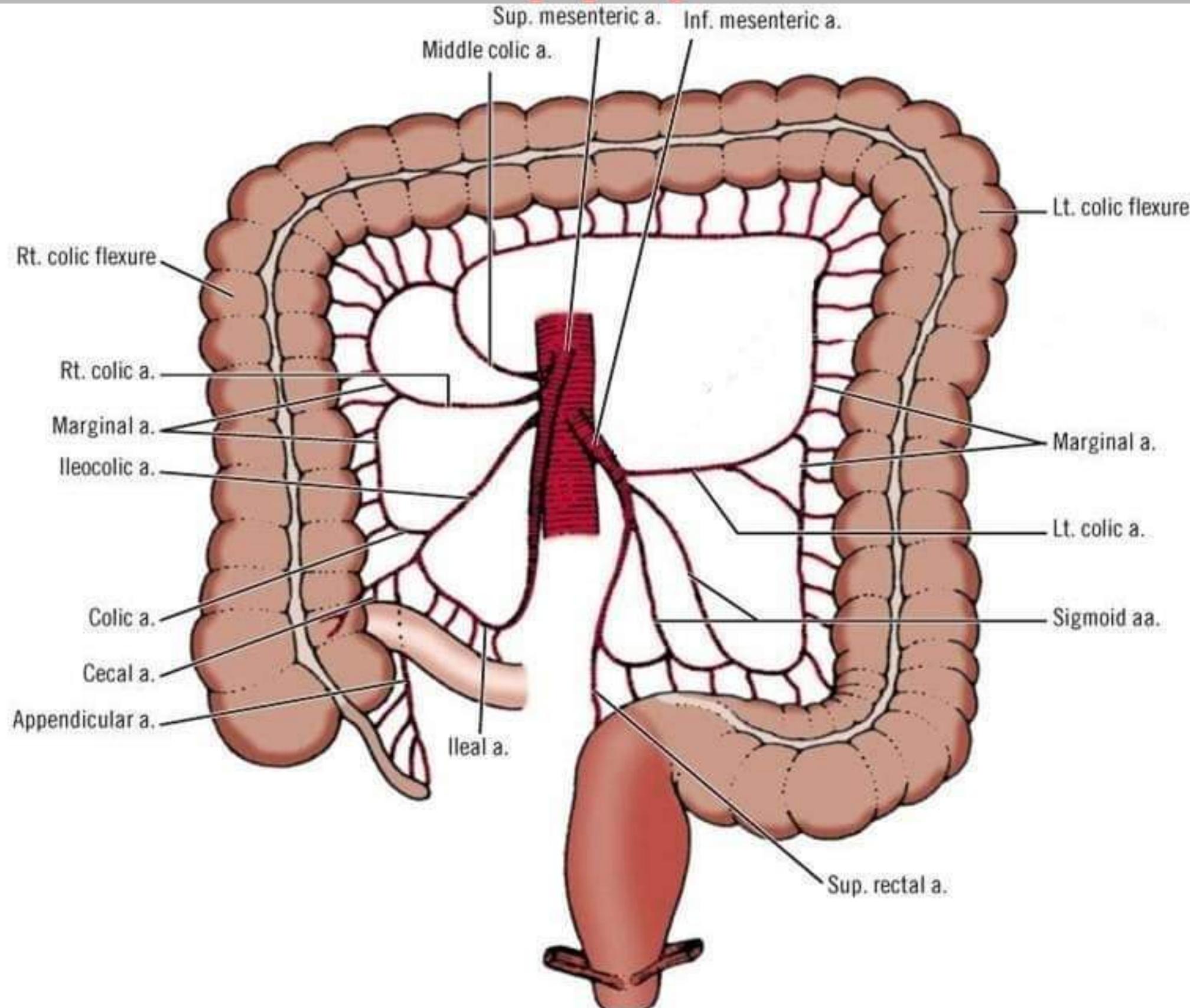

Blood supply of the Appendix



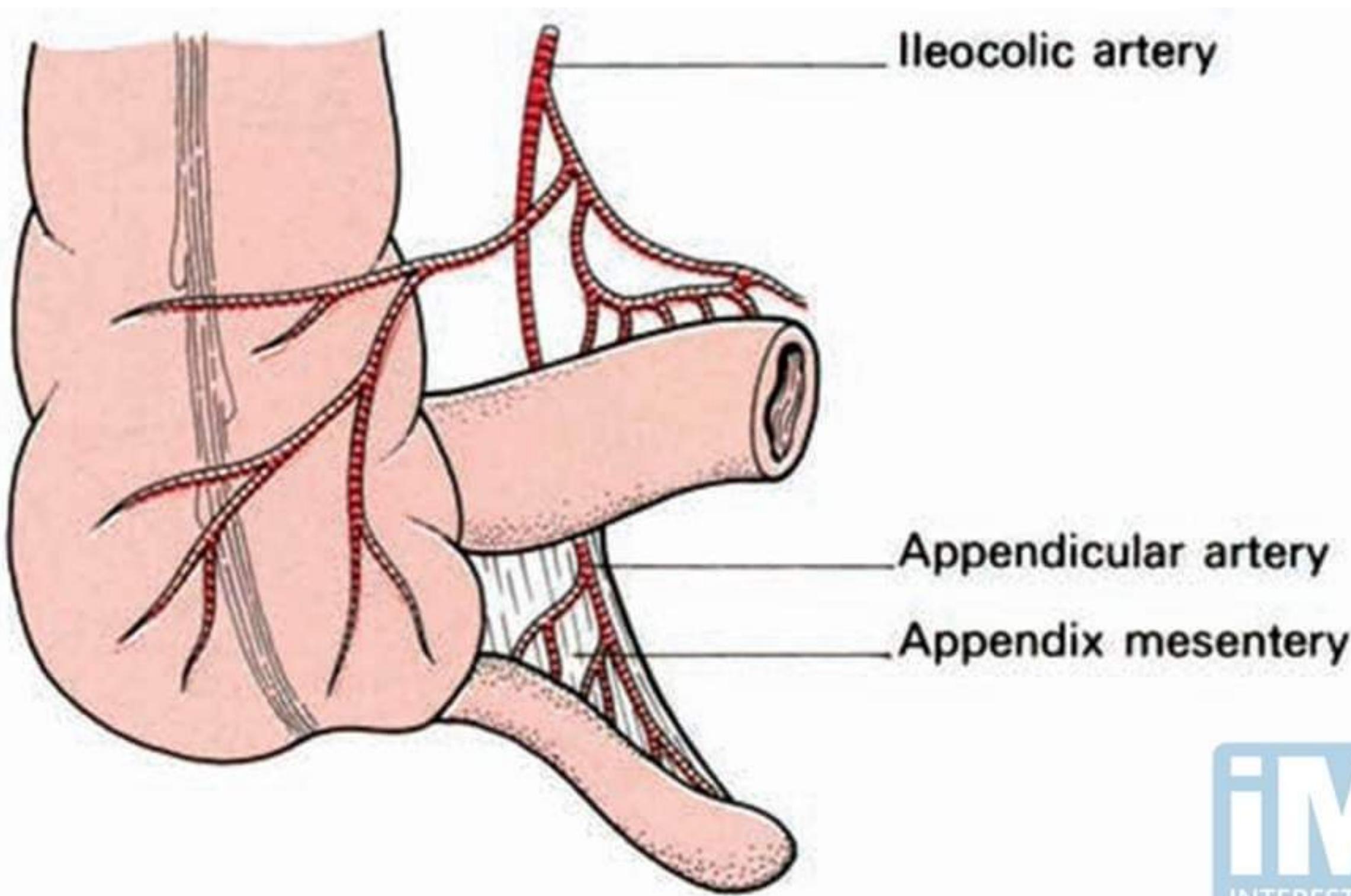

Blood supply of the Gastrointestinal tract



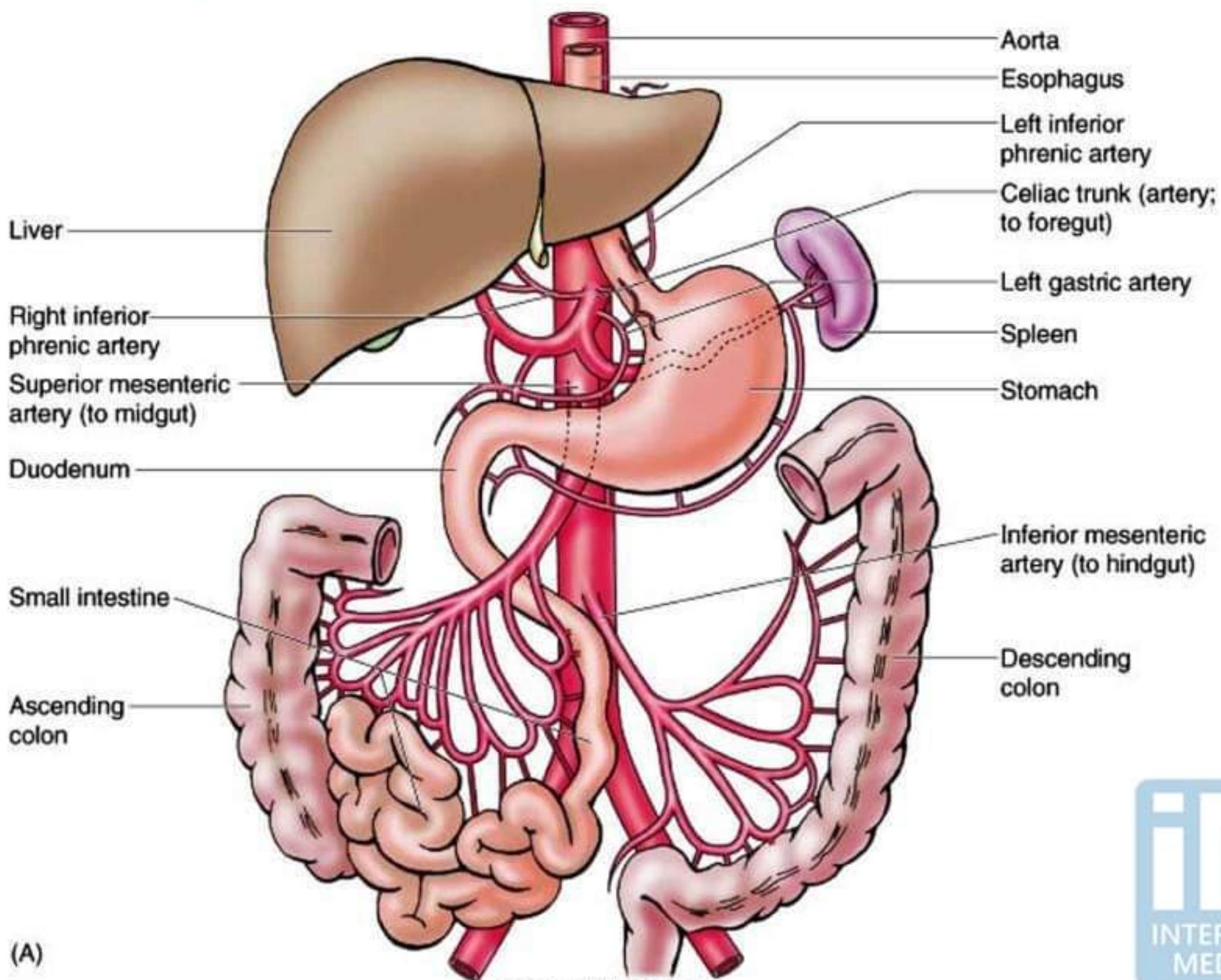

Arteries of Jejunum



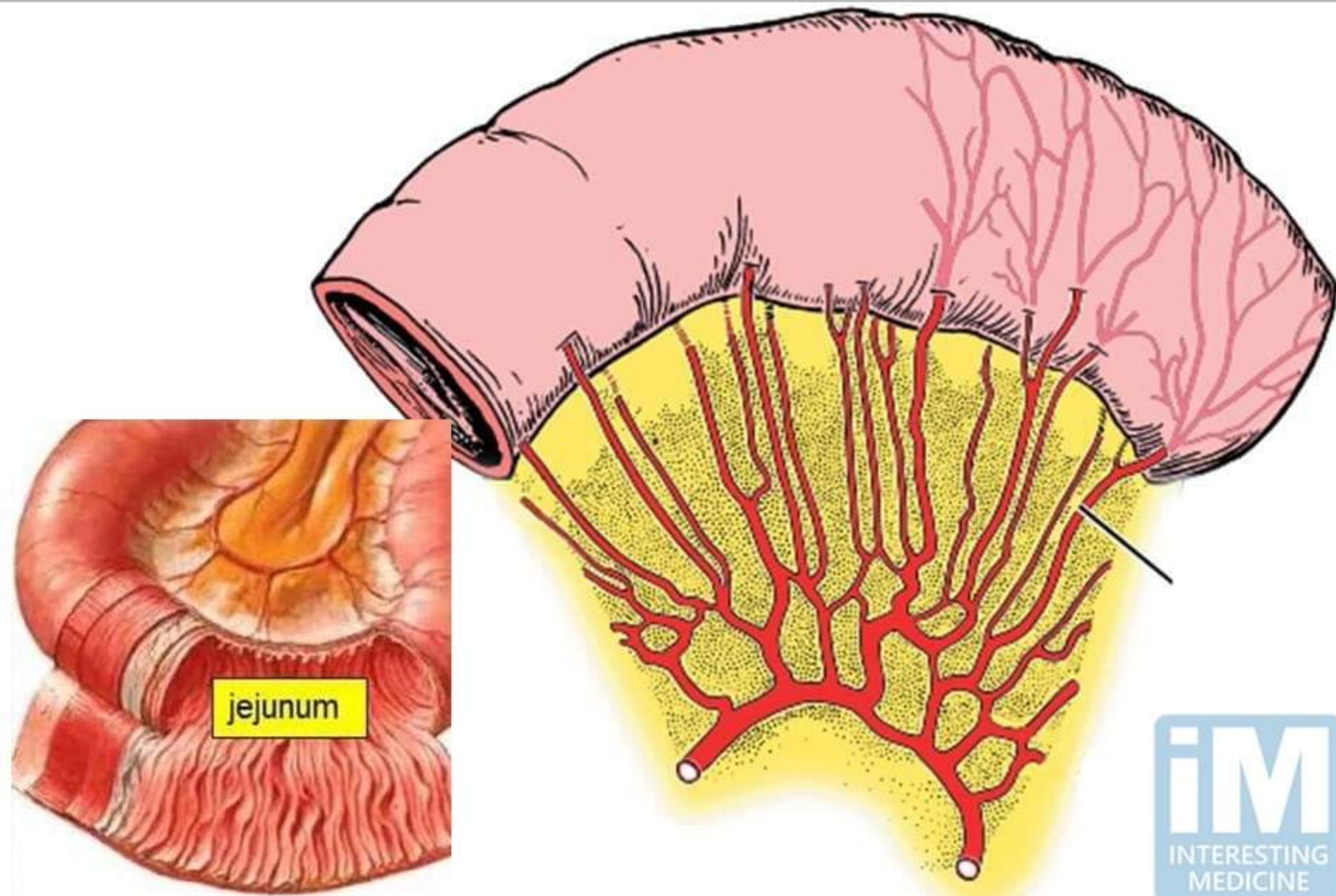

Arteries of Ileum



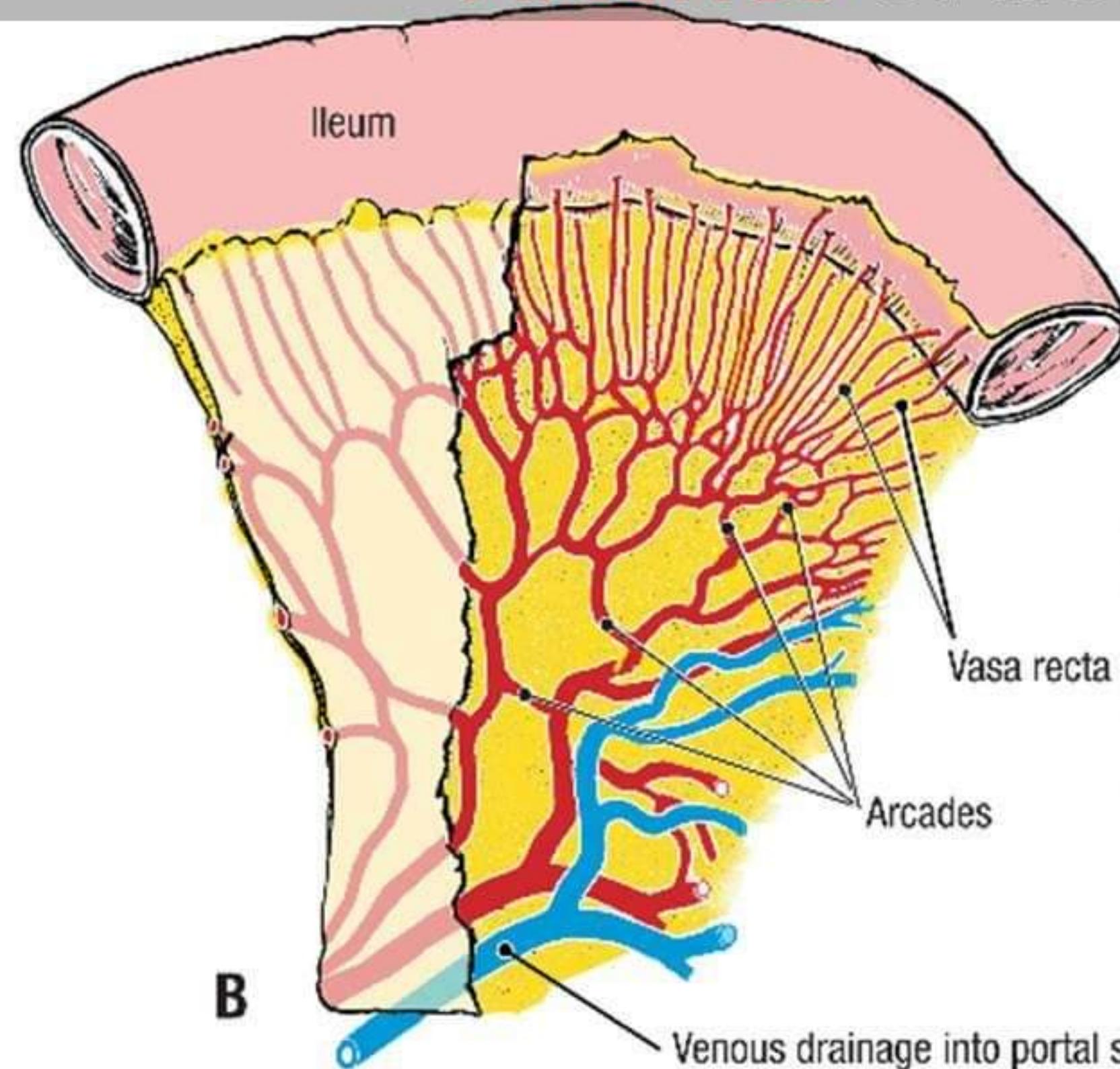

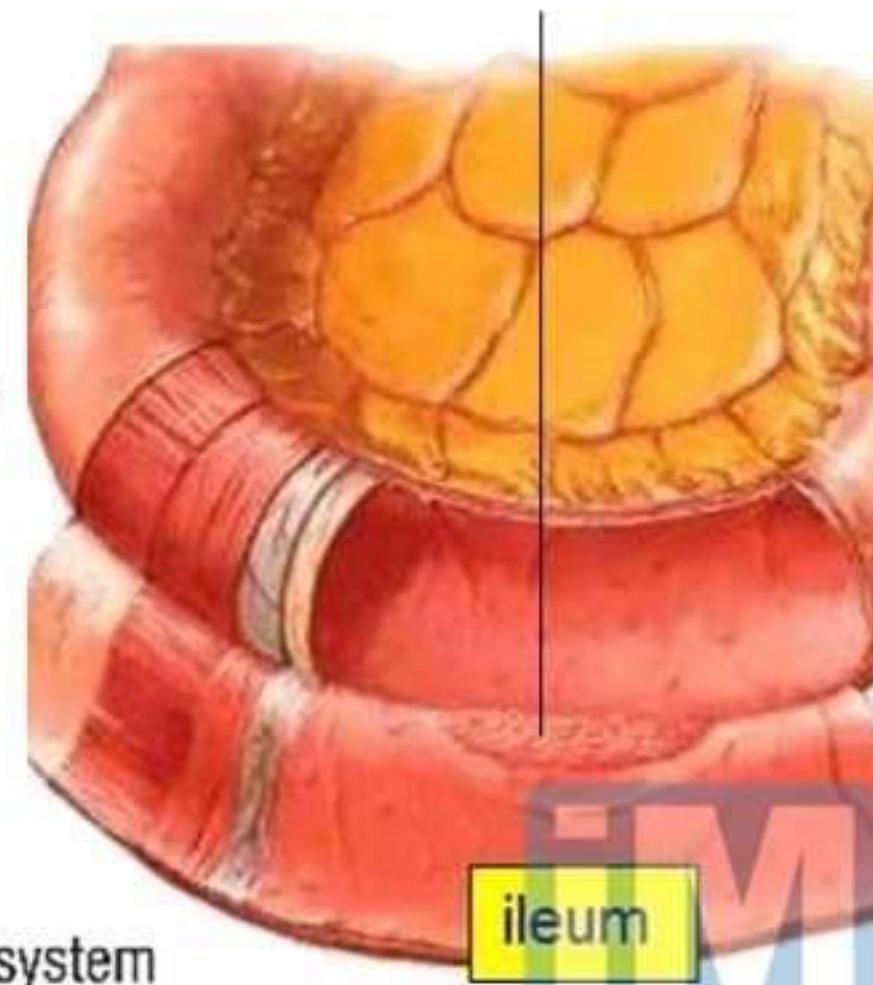

Jejunum Vs. Ileum



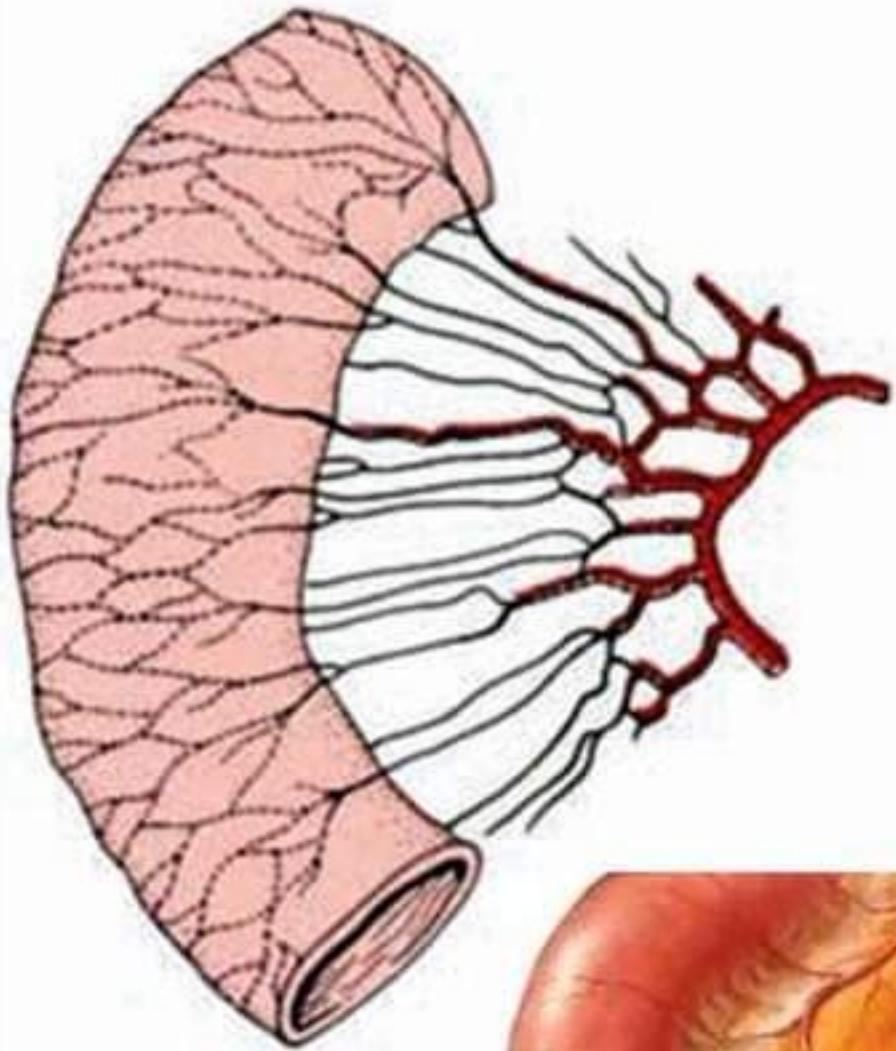

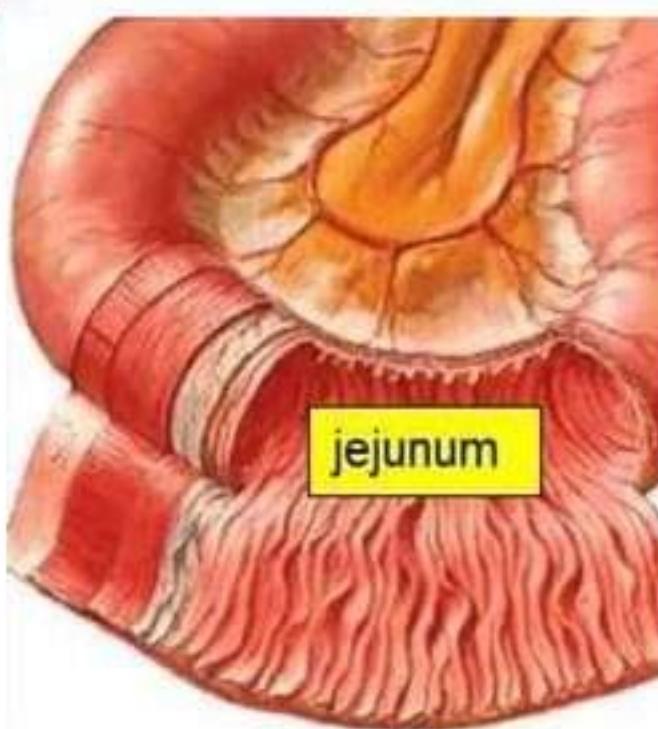

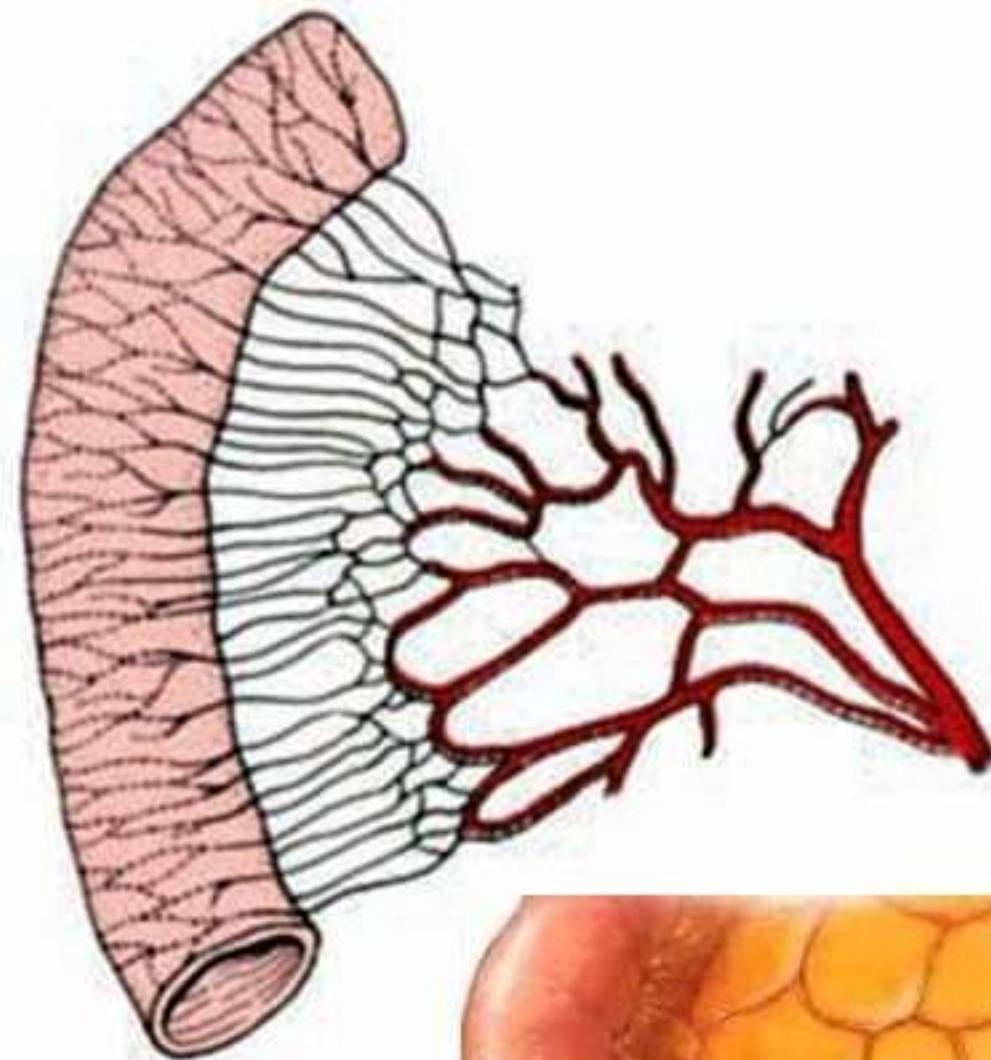

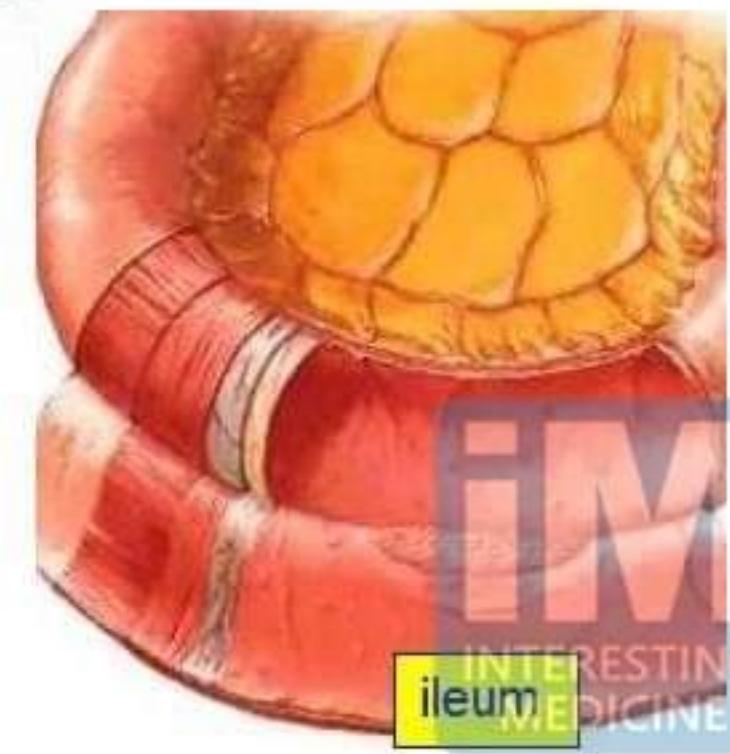

Coeliac artery/Coeliac axis



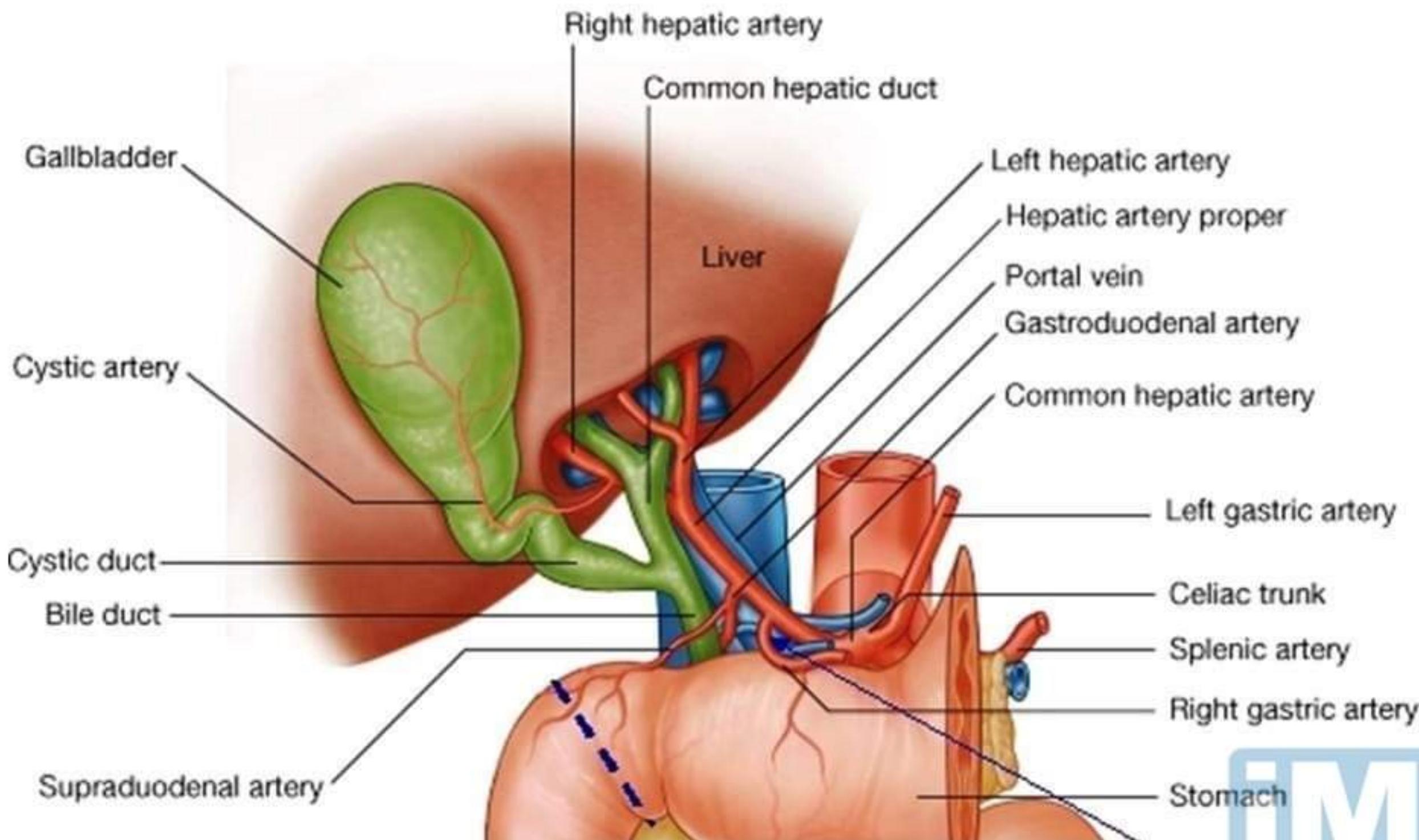

Portal Venous system



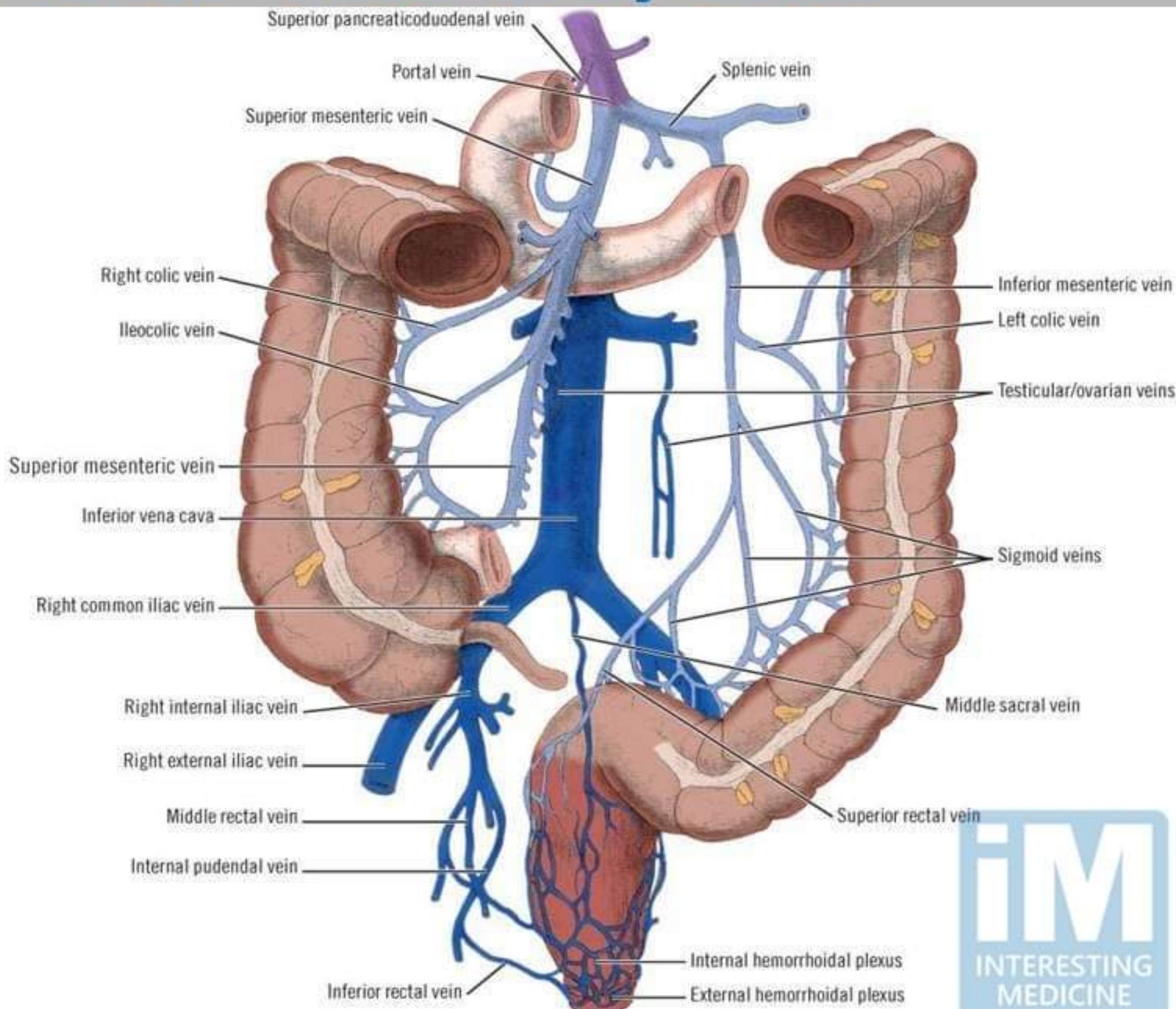

Coeliac artery/Coeliac axis



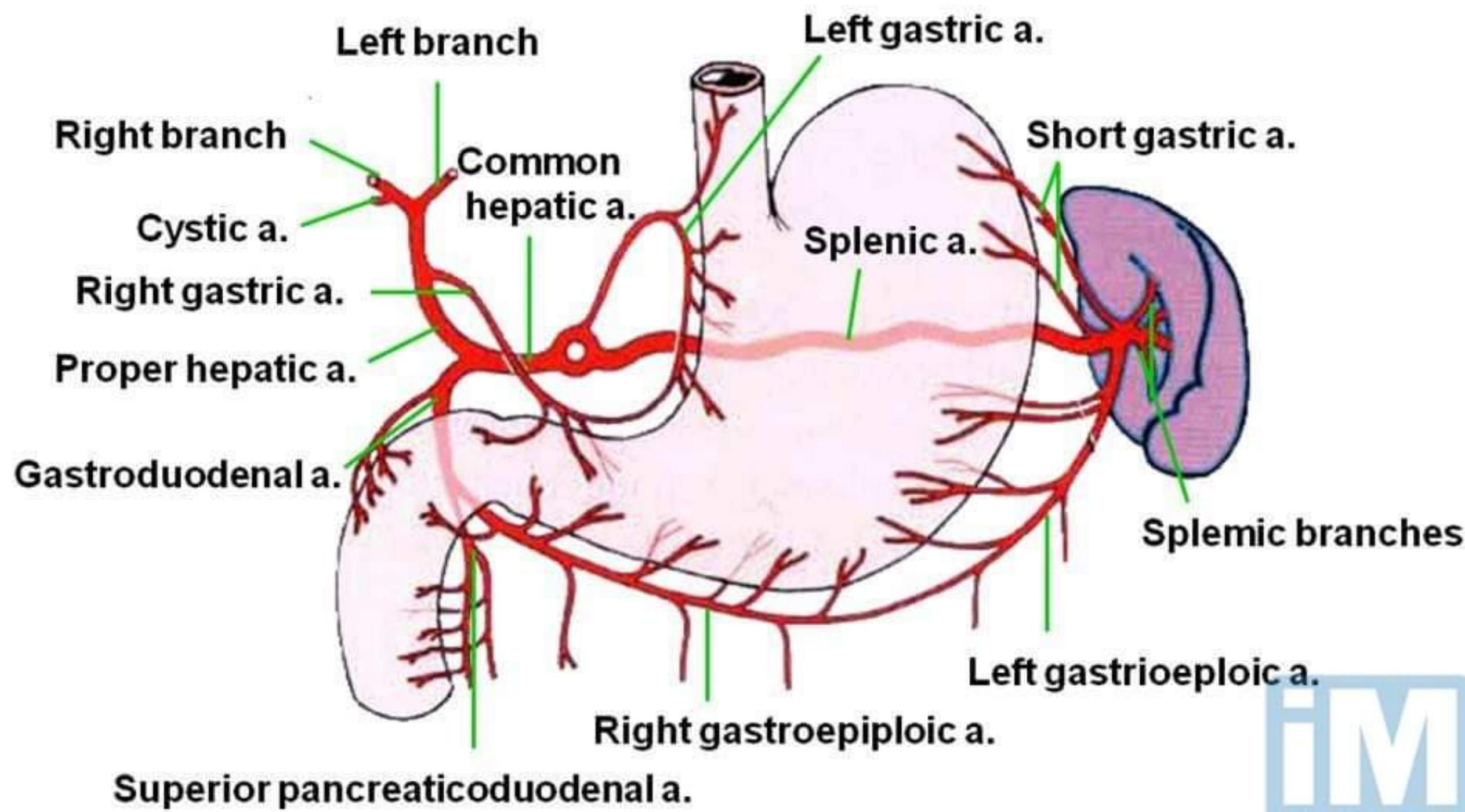

Blood supply of the liver

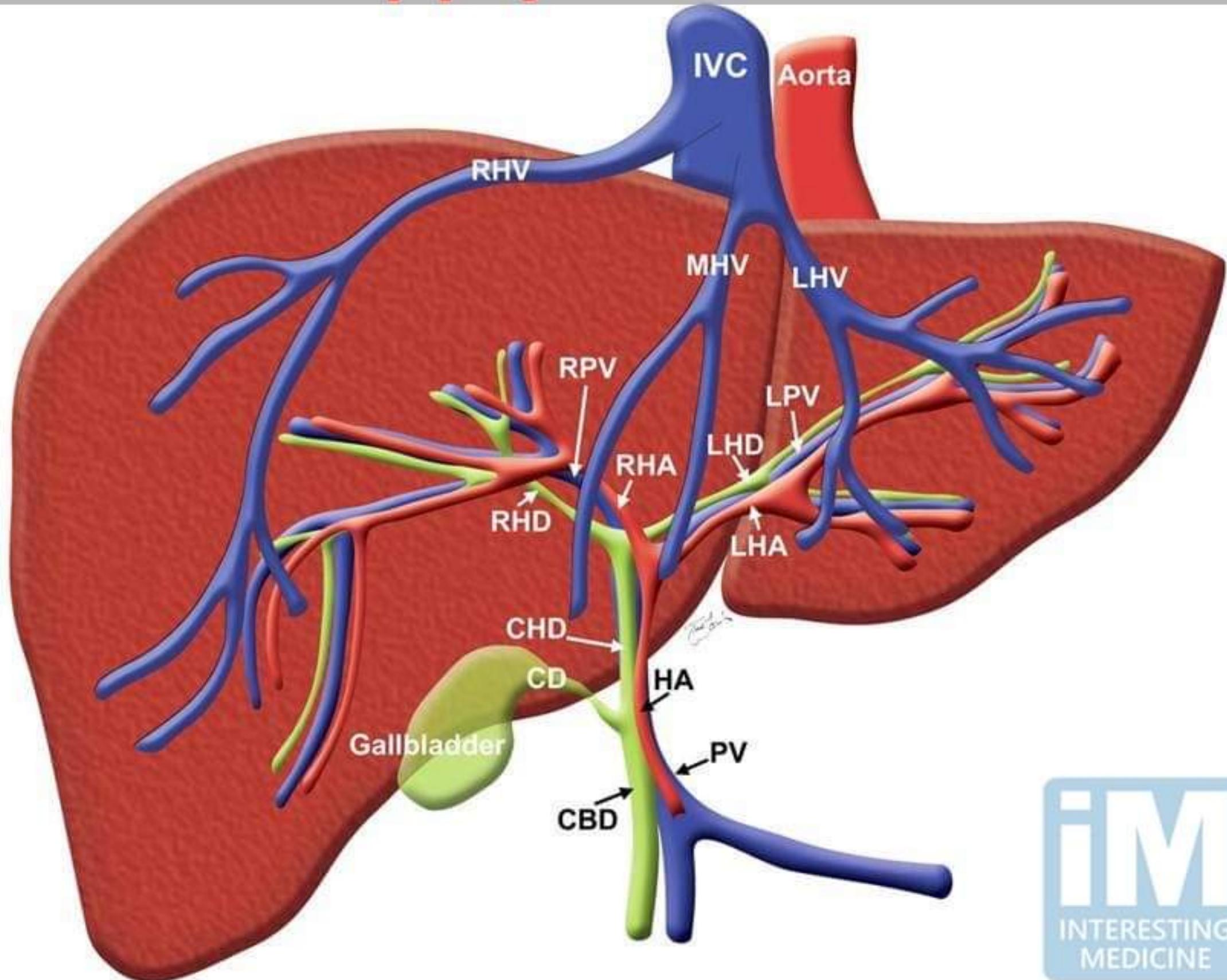

Segmental blood supply of Liver

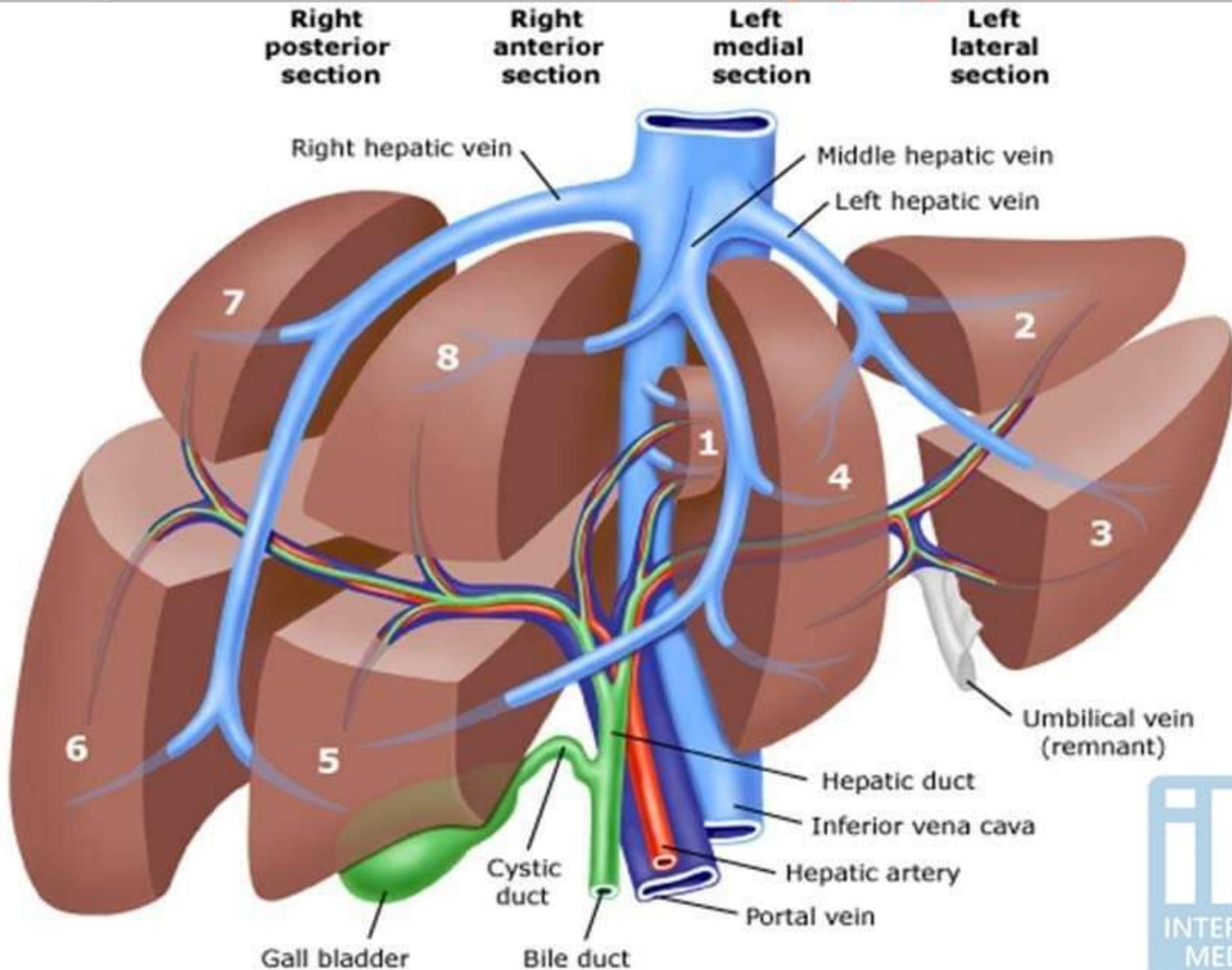

Blood supply of the Gall bladder

Calot's triangle



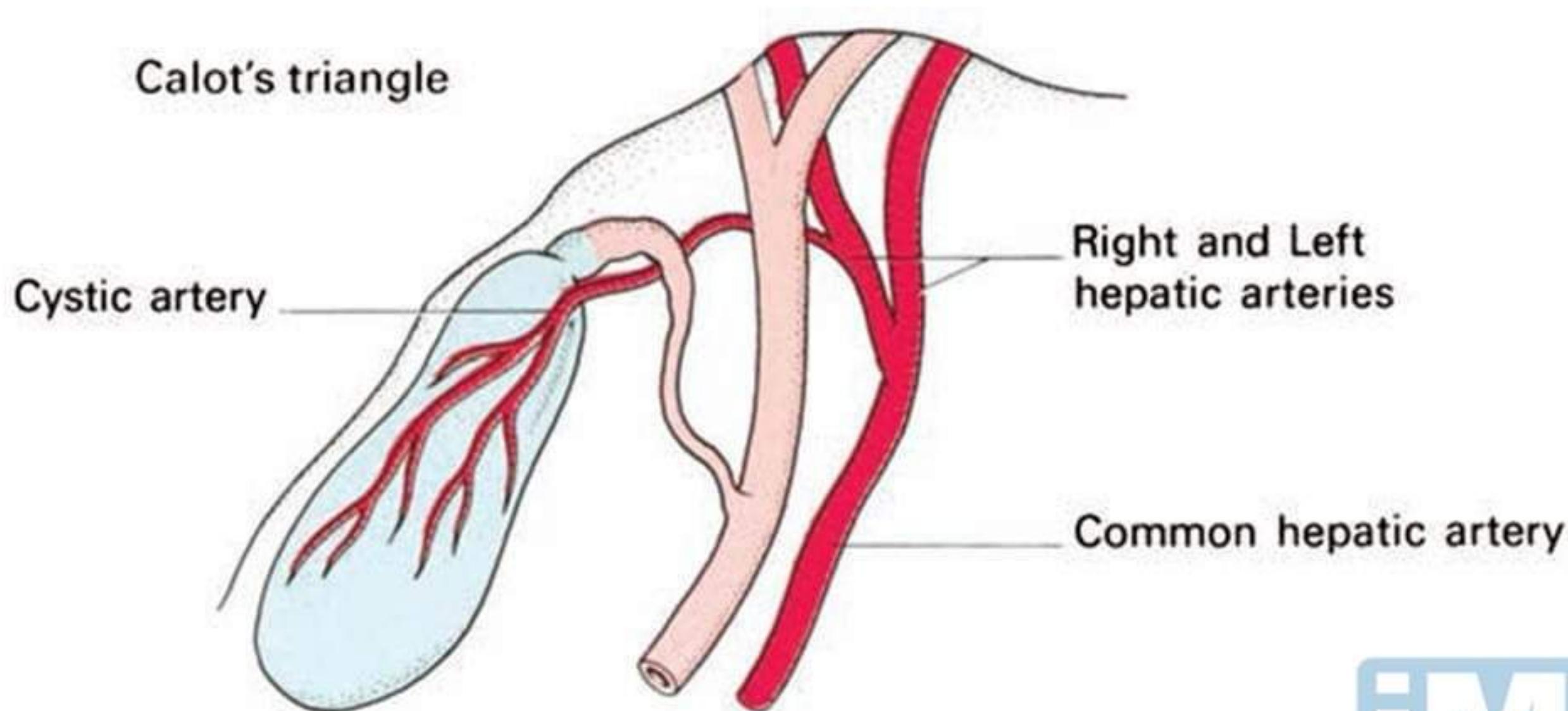

Abnormal origin of Cystic artery



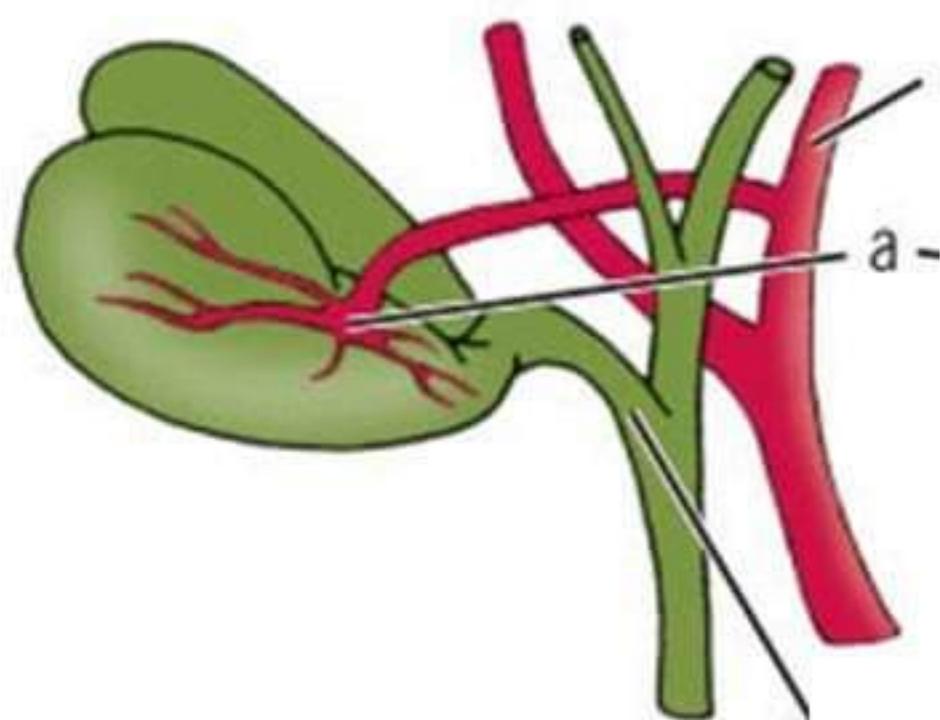

A



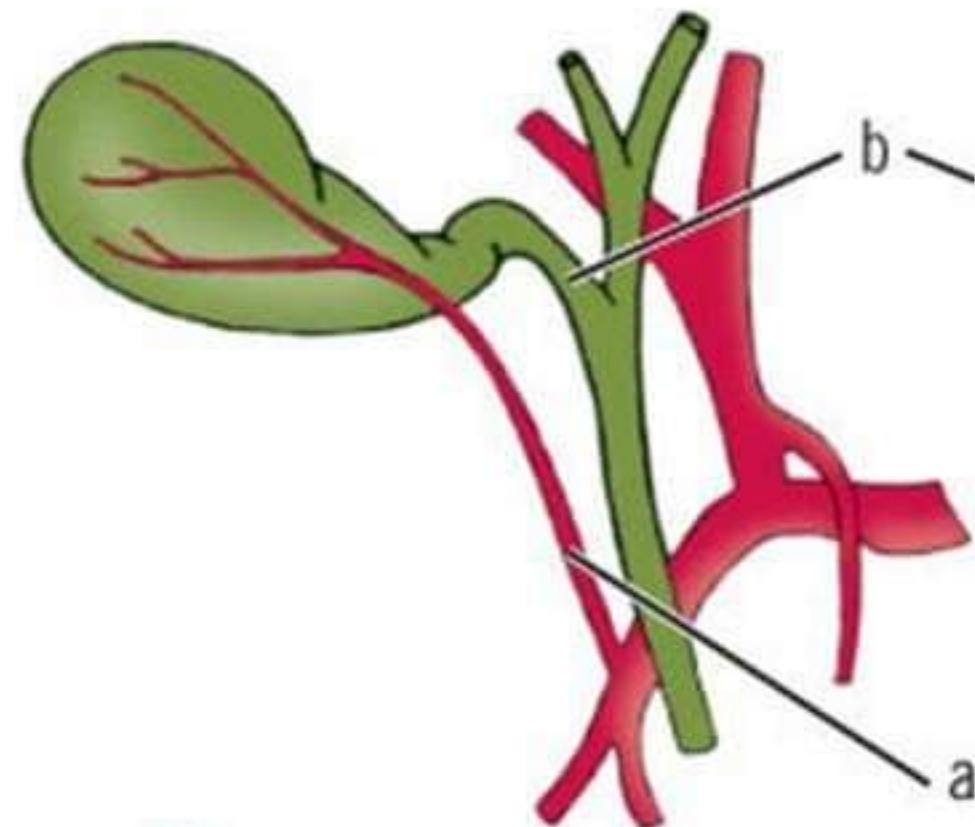

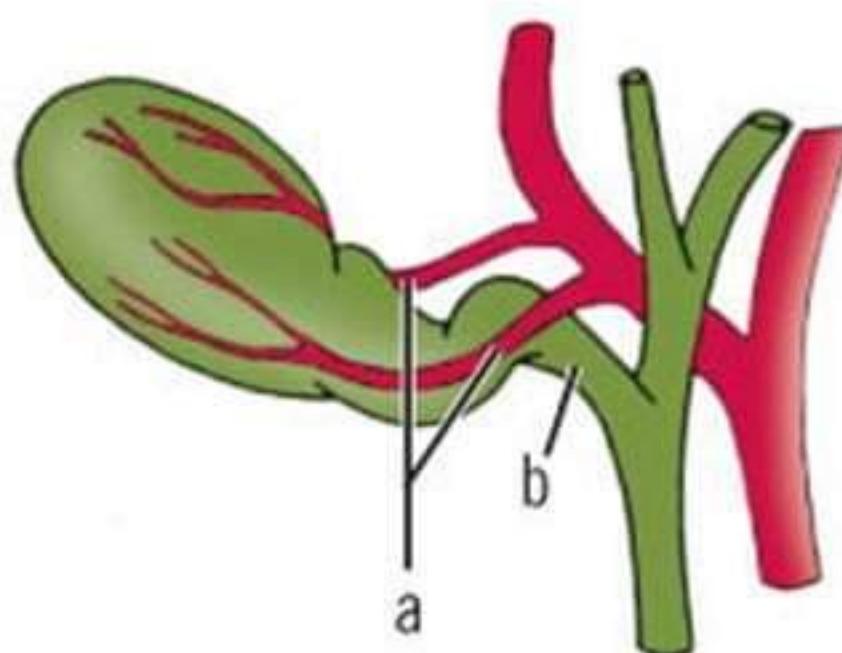

Blood supply of the Pancreas



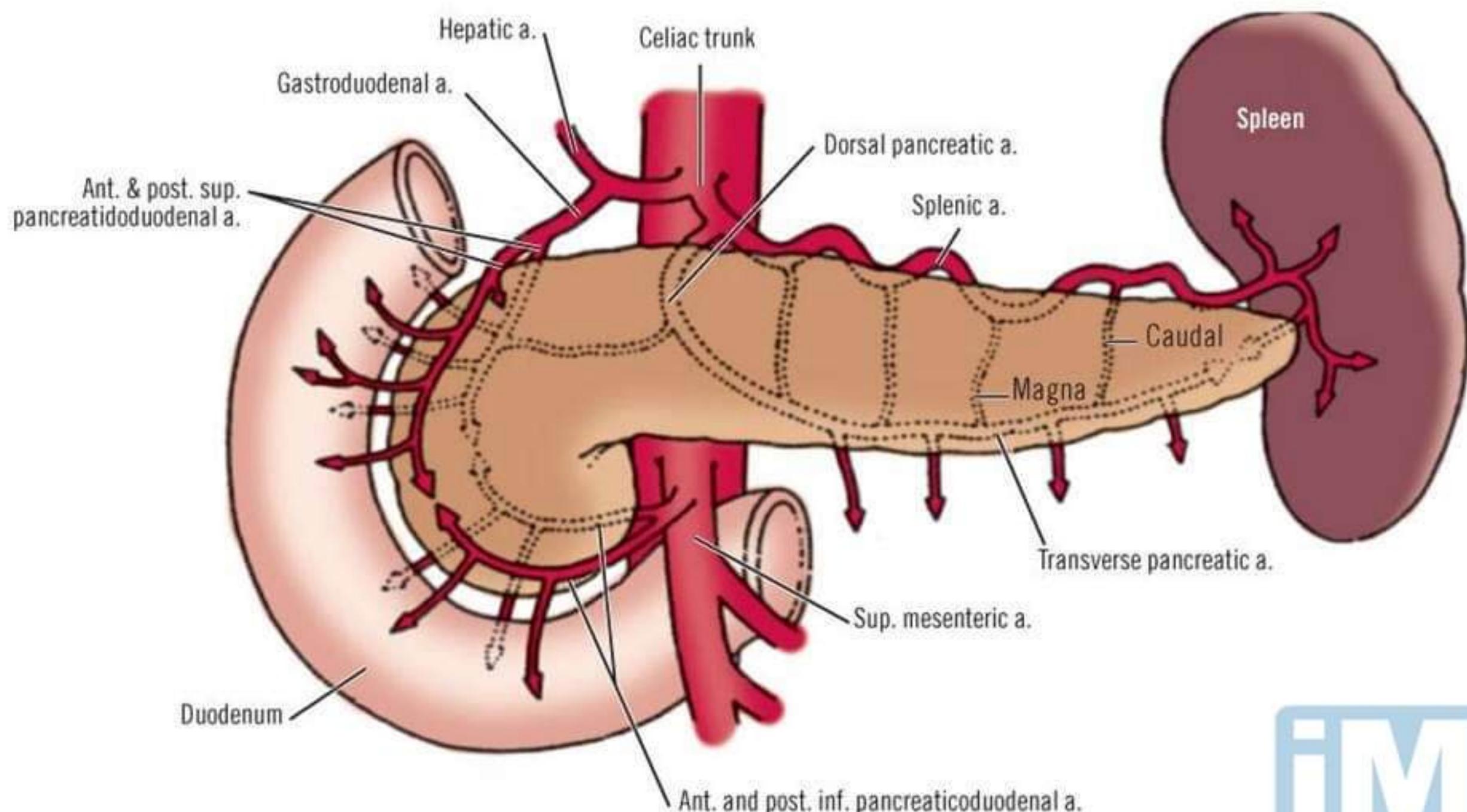

Blood supply of the Spleen



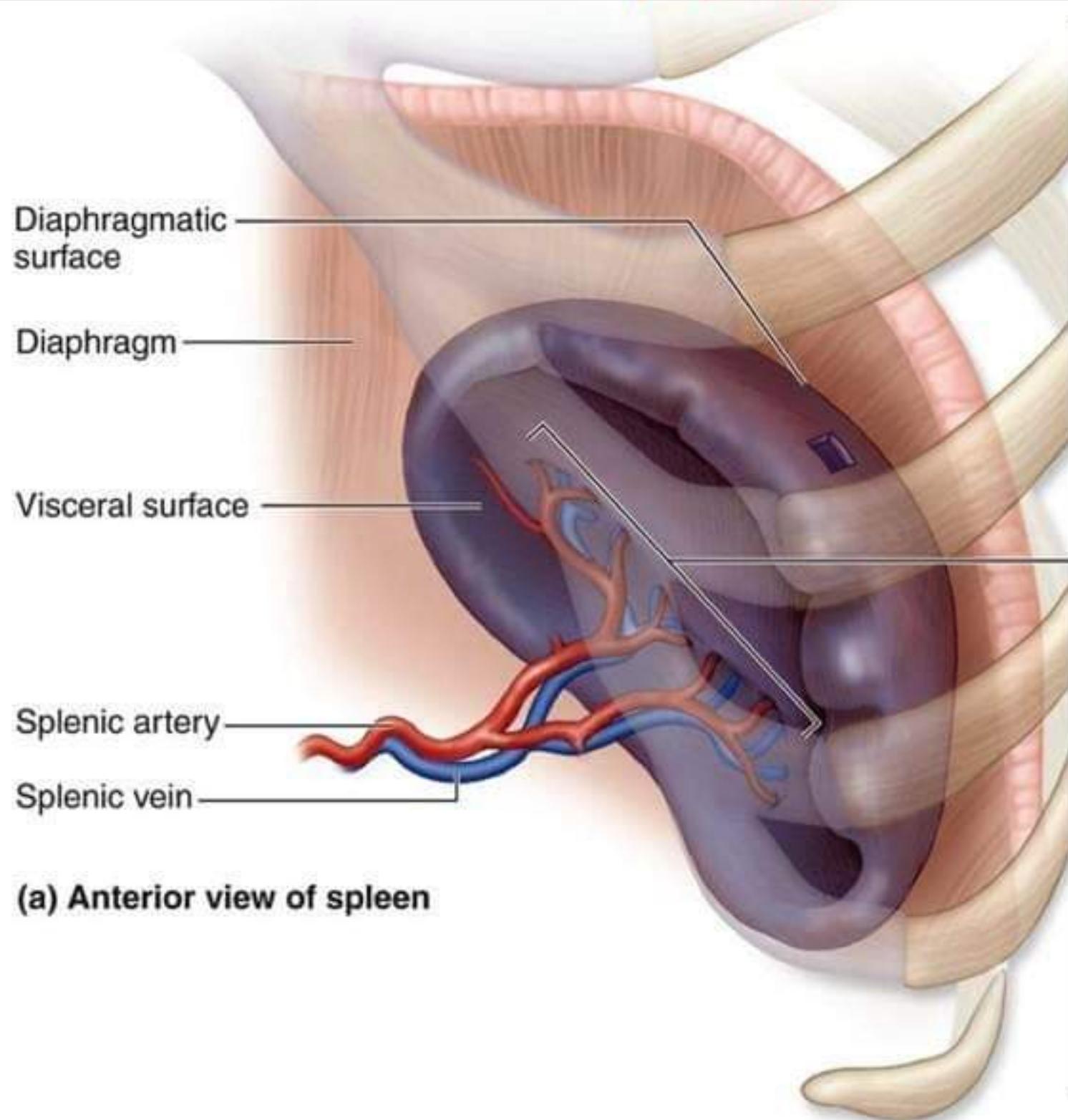

(a) Anterior view of spleen

